MP Debray, A Khalil

Femme, 55 ans.

Bilan d'extension d'une masse pulmonaire









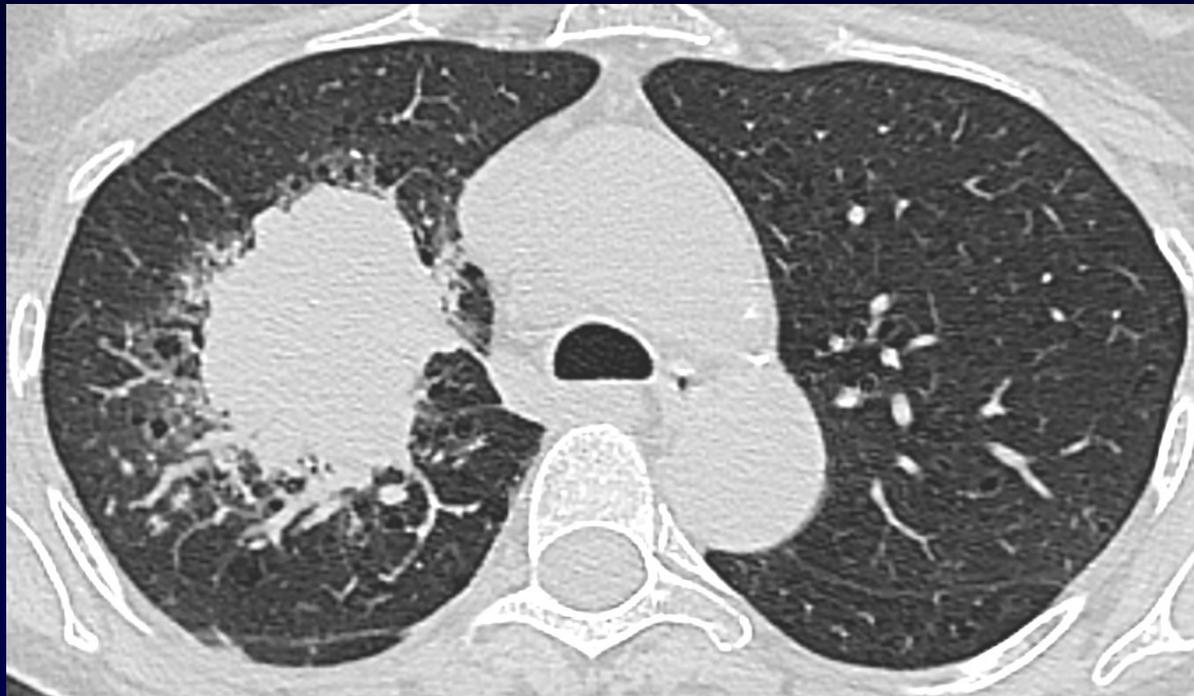

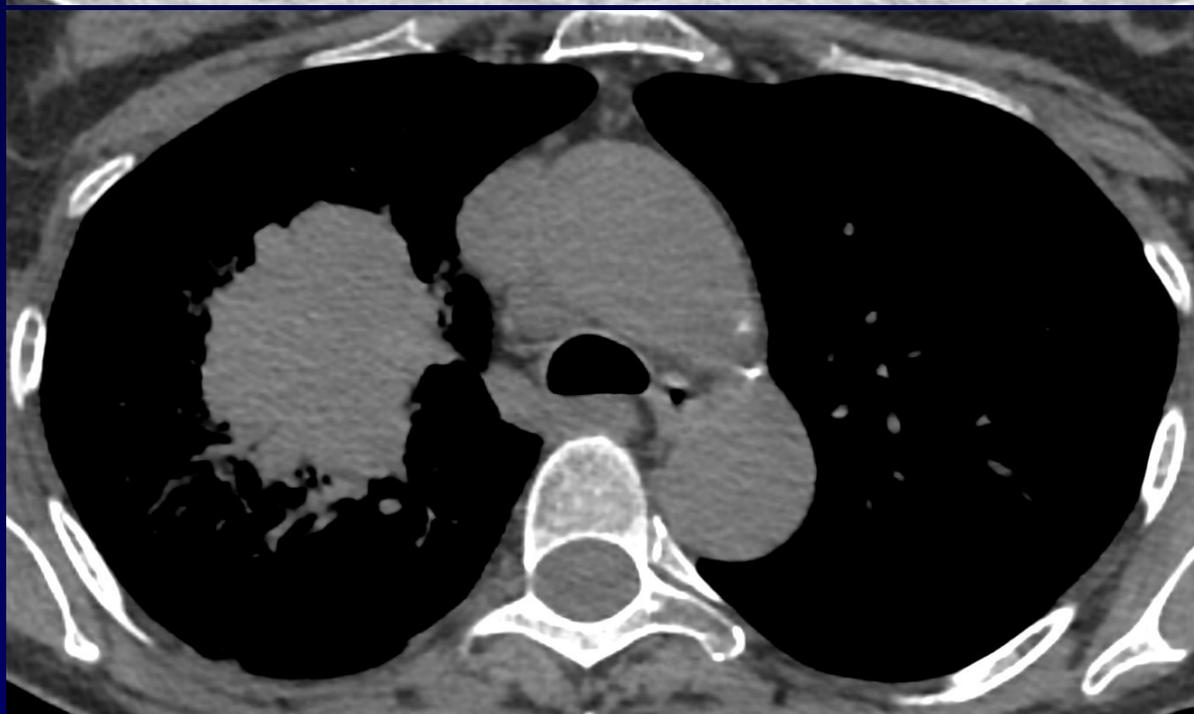

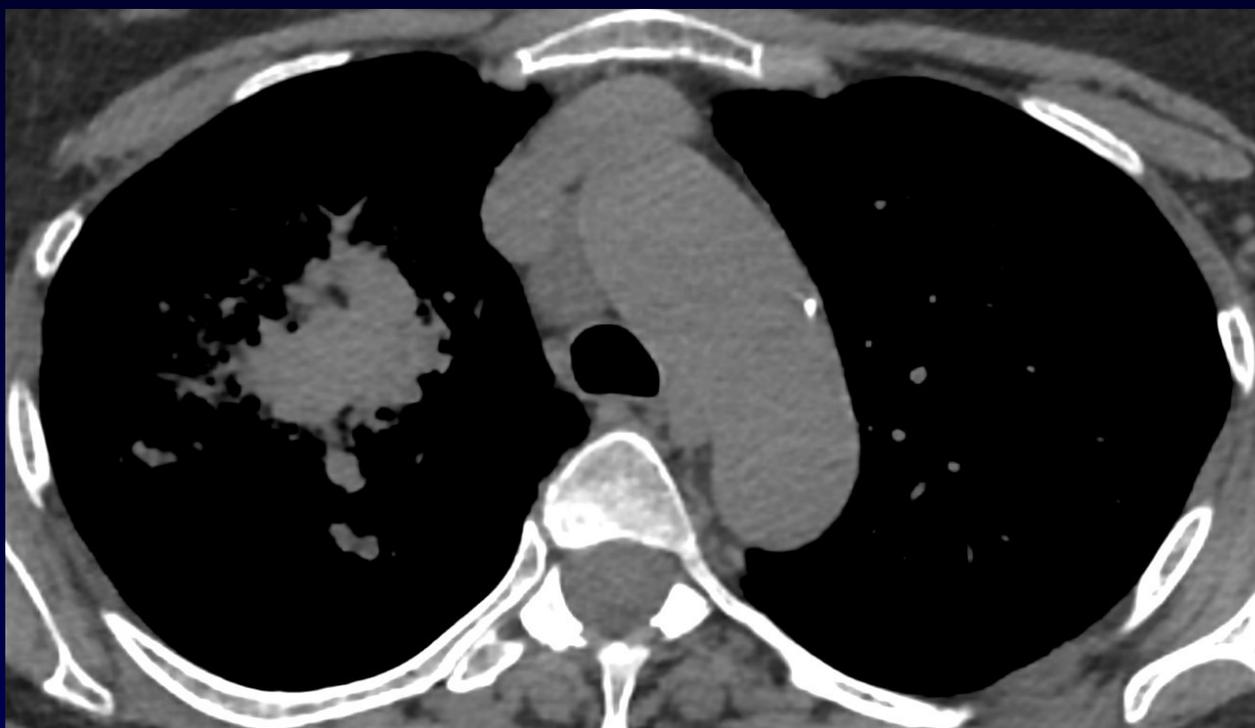

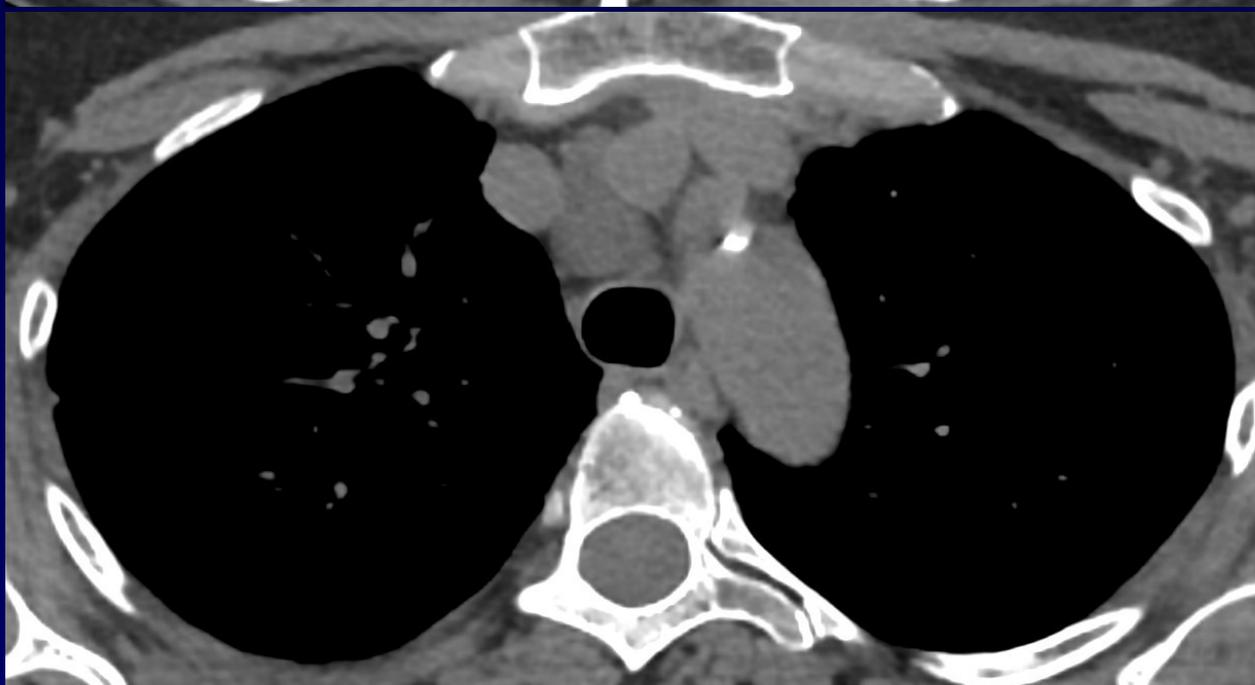

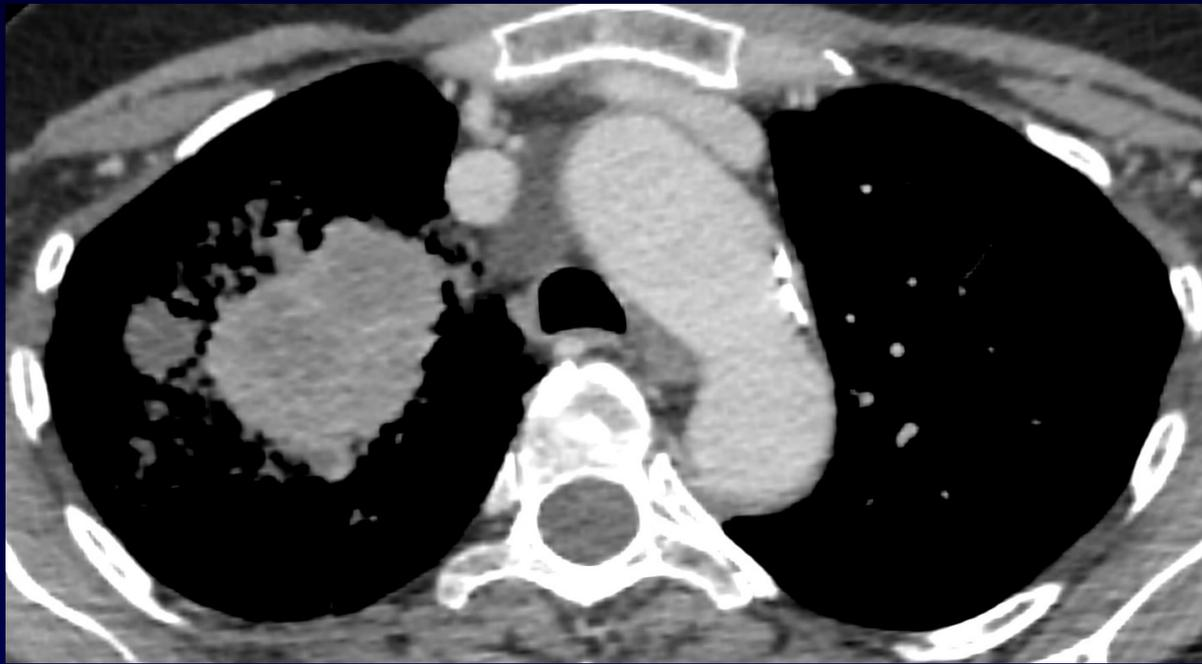

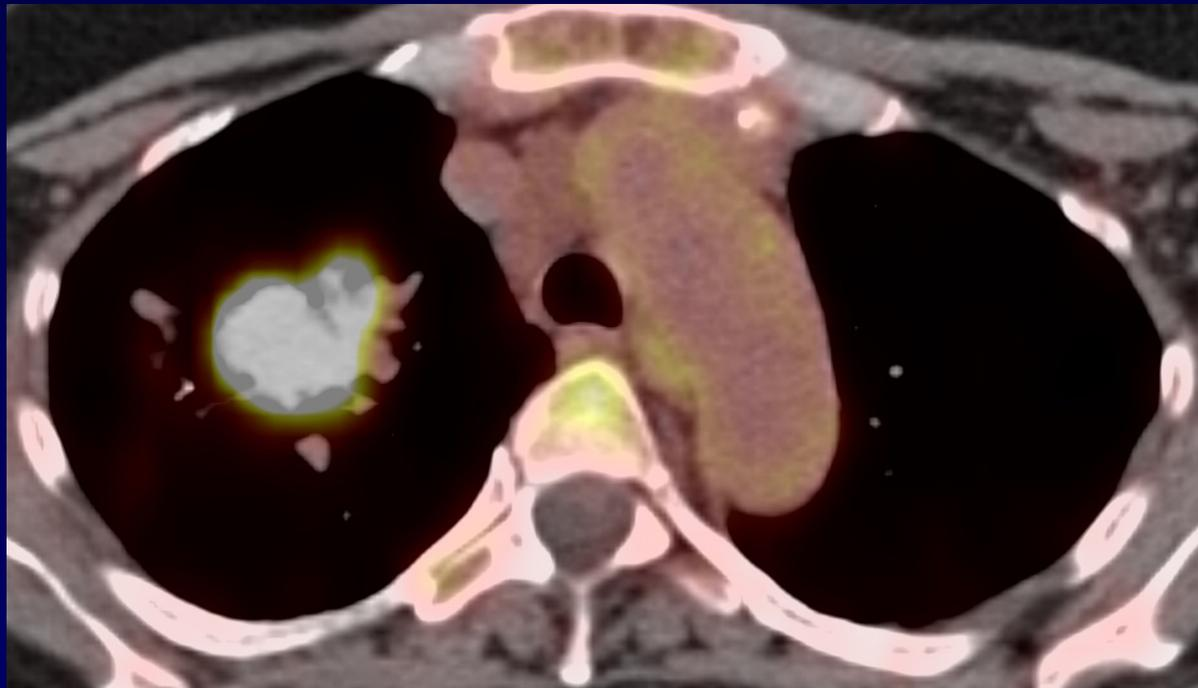

**Diagnostic ?**



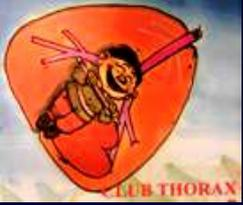

# Diagnostic

Diverticule péricardique



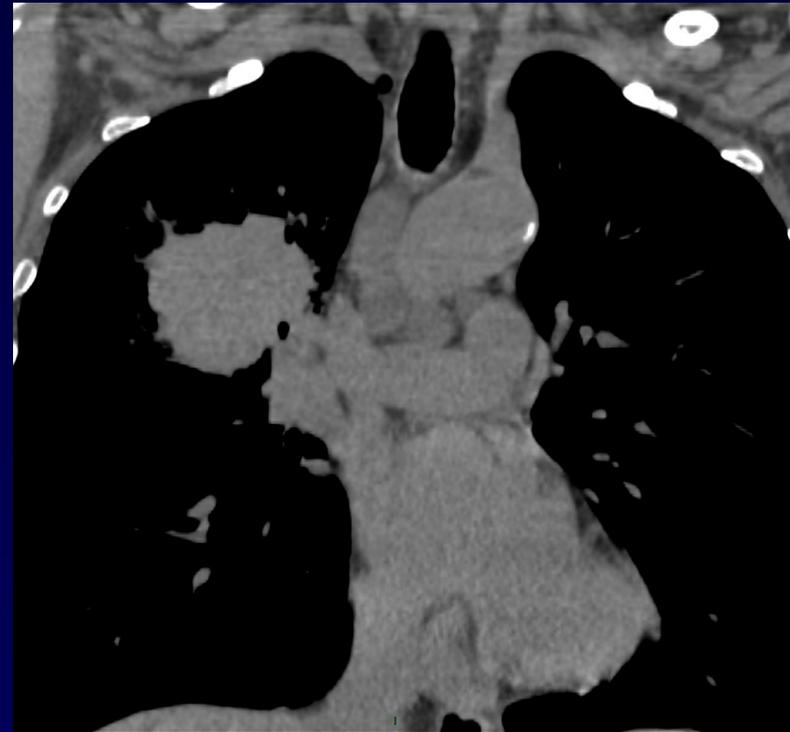

*À ne pas prendre pour une adénomégalie !*