

A. Khalil, MP Debray

femme de 35 ans

Bilan pré-transplantation cardiaque

Quelle est l'anomalie importante pour ce bilan?













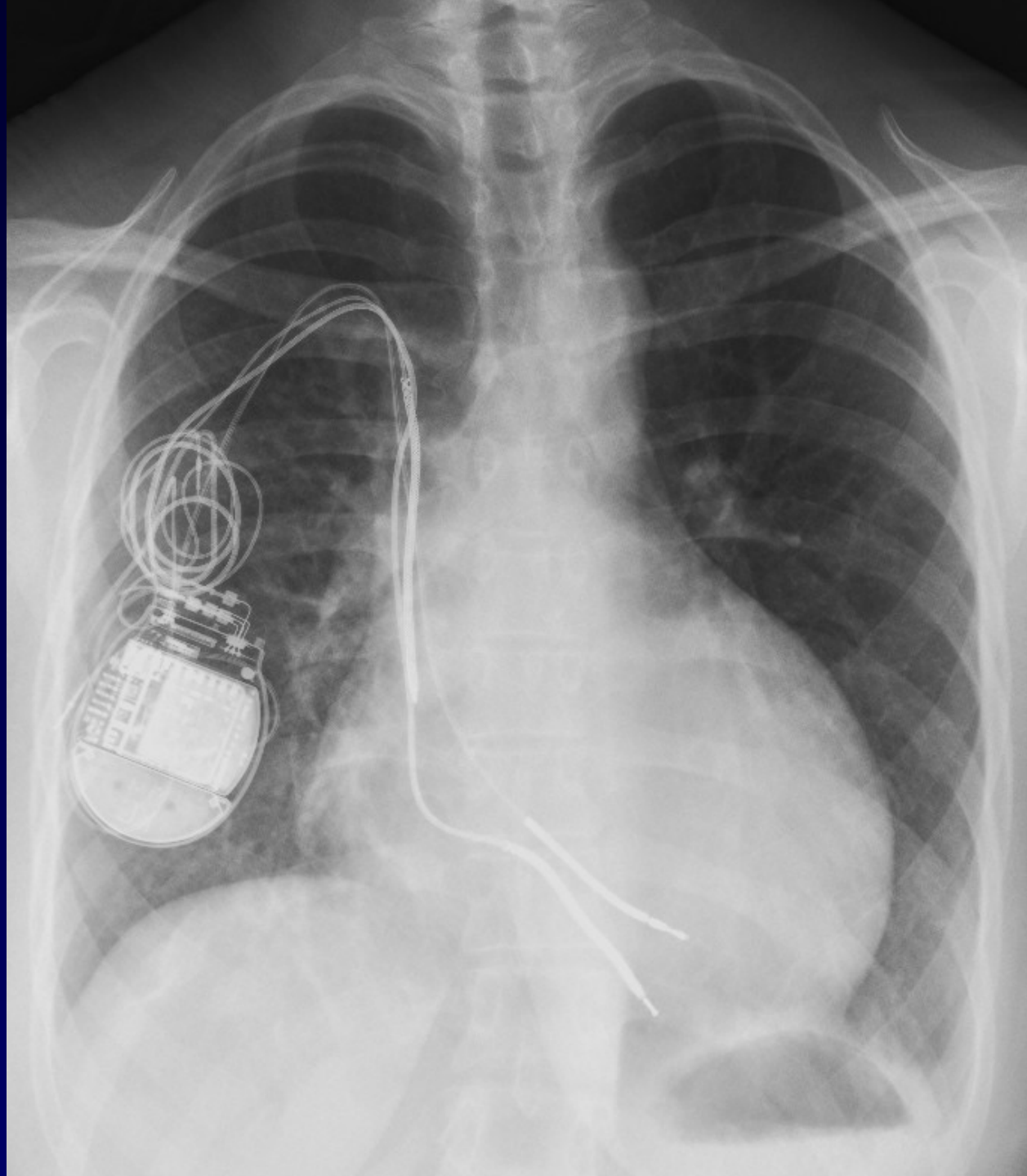

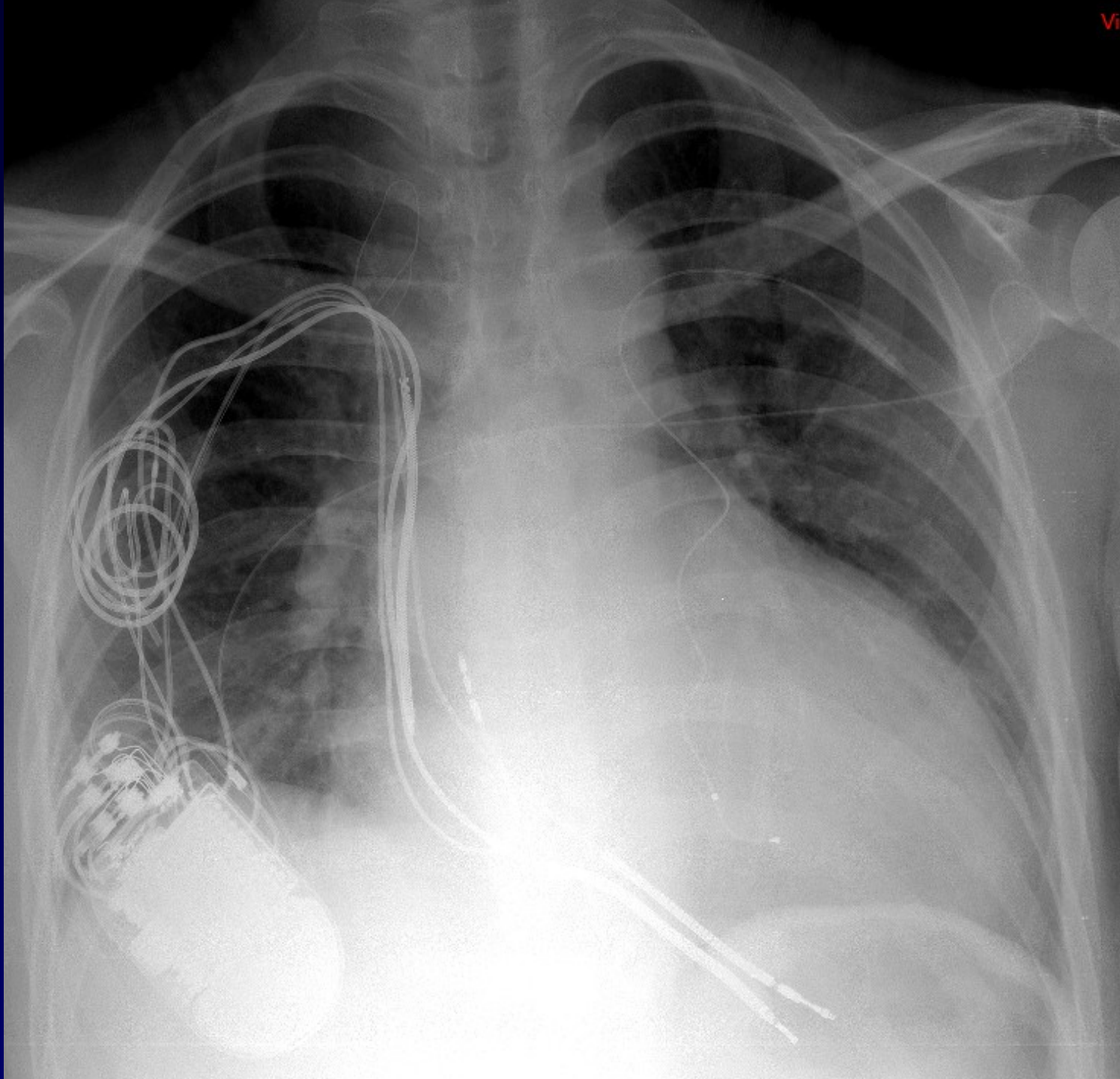

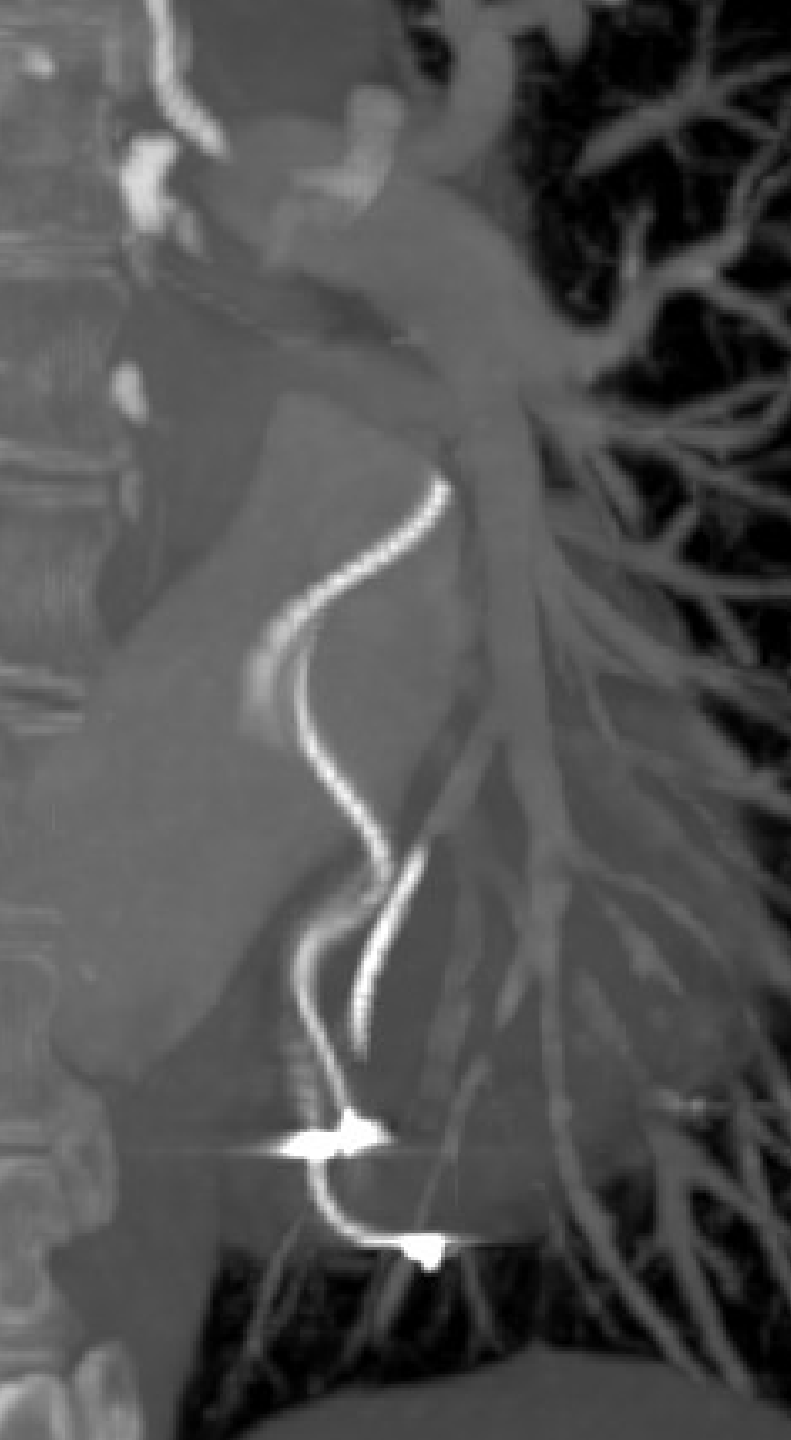

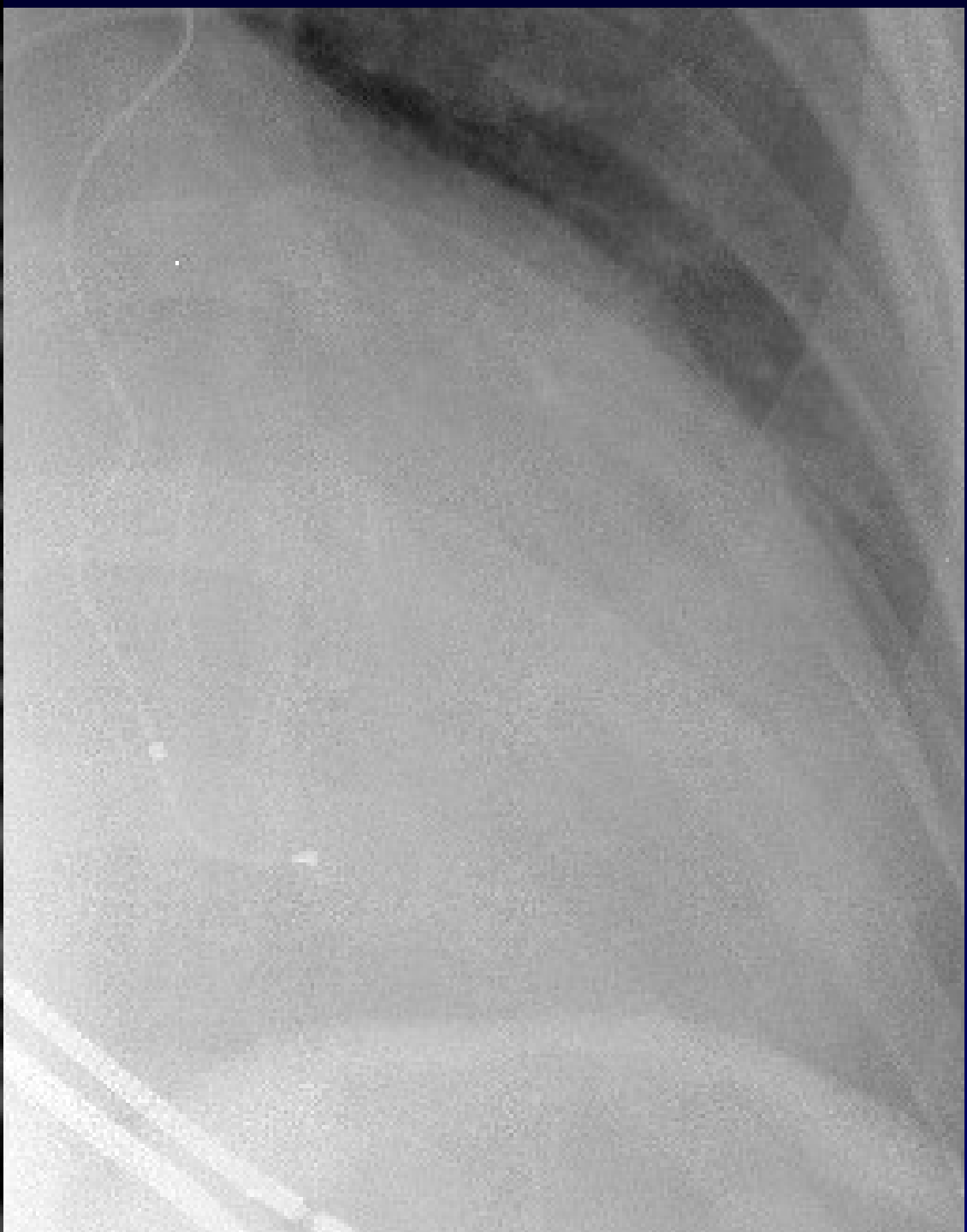

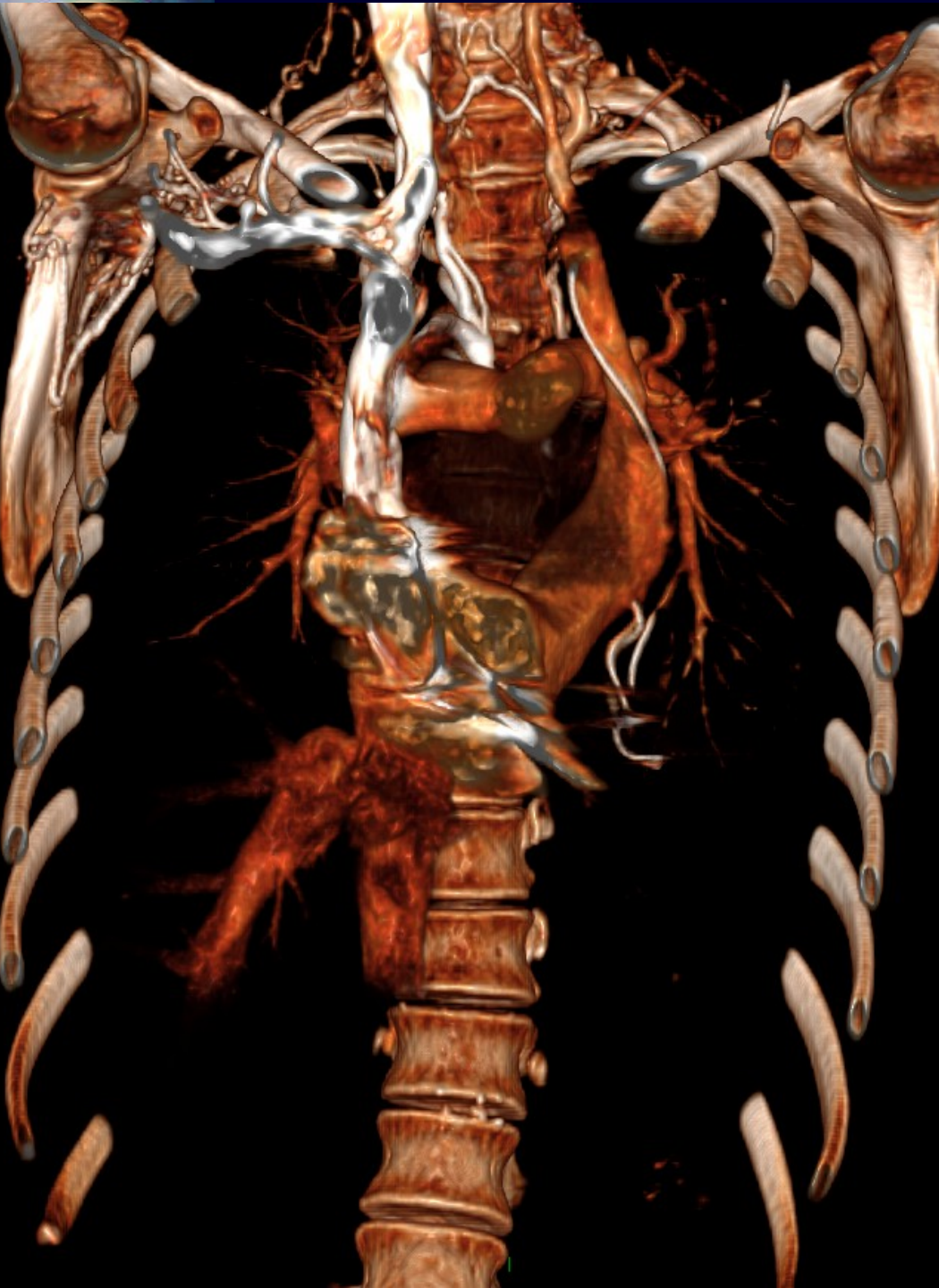

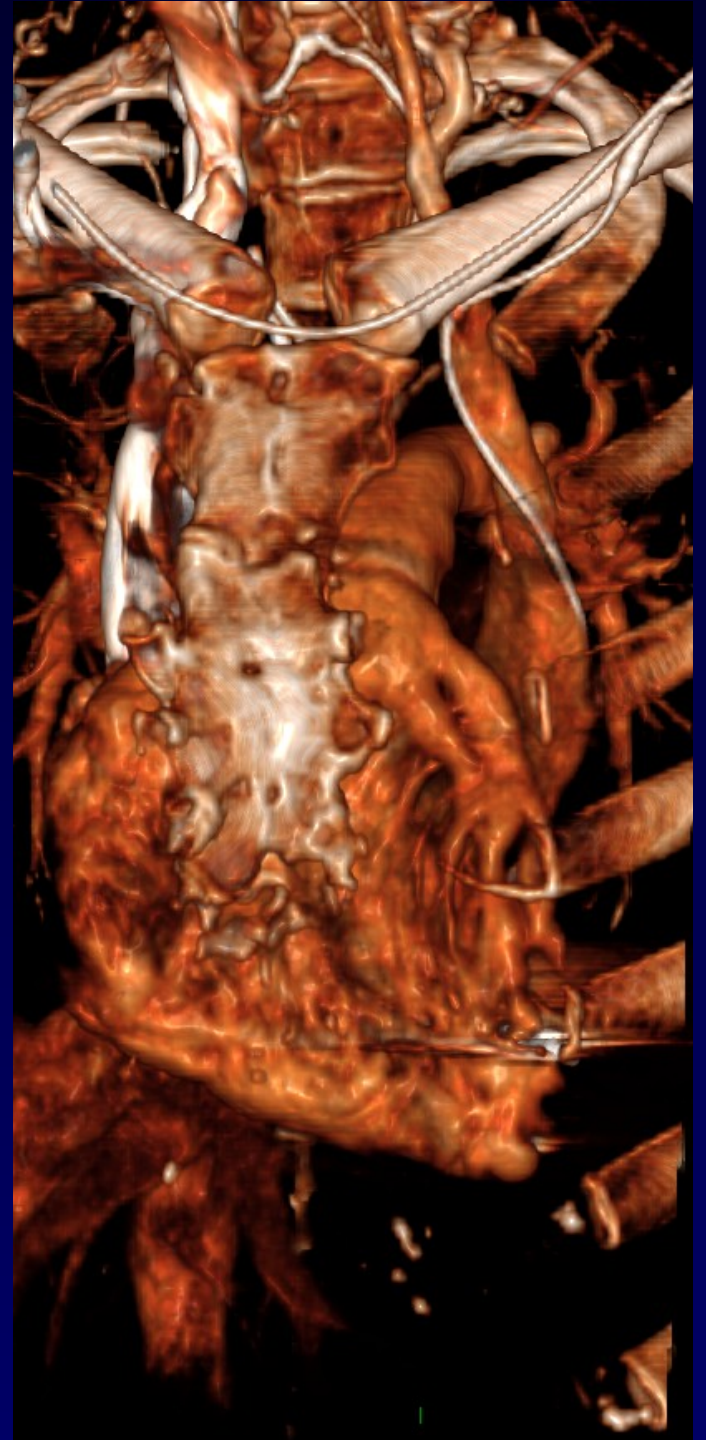

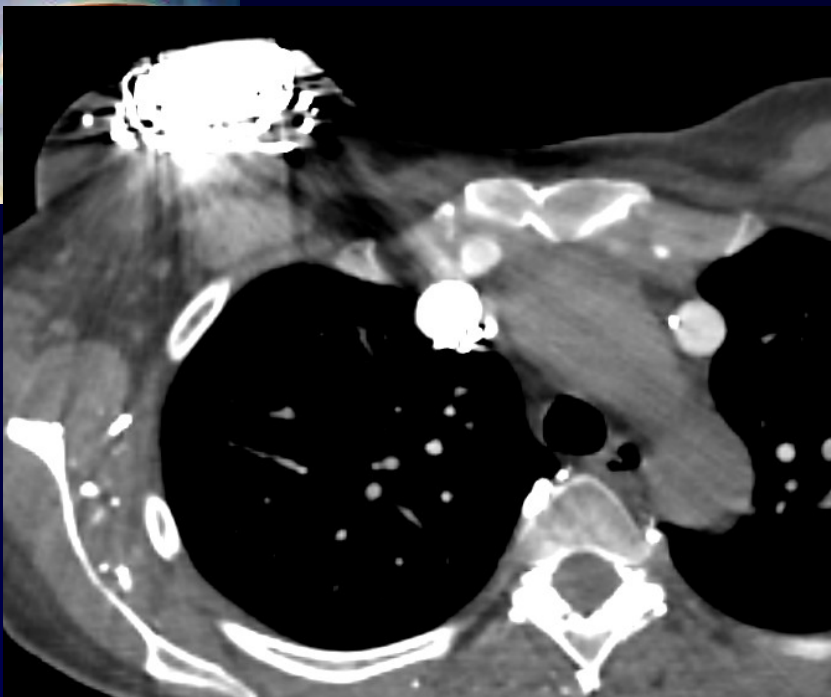

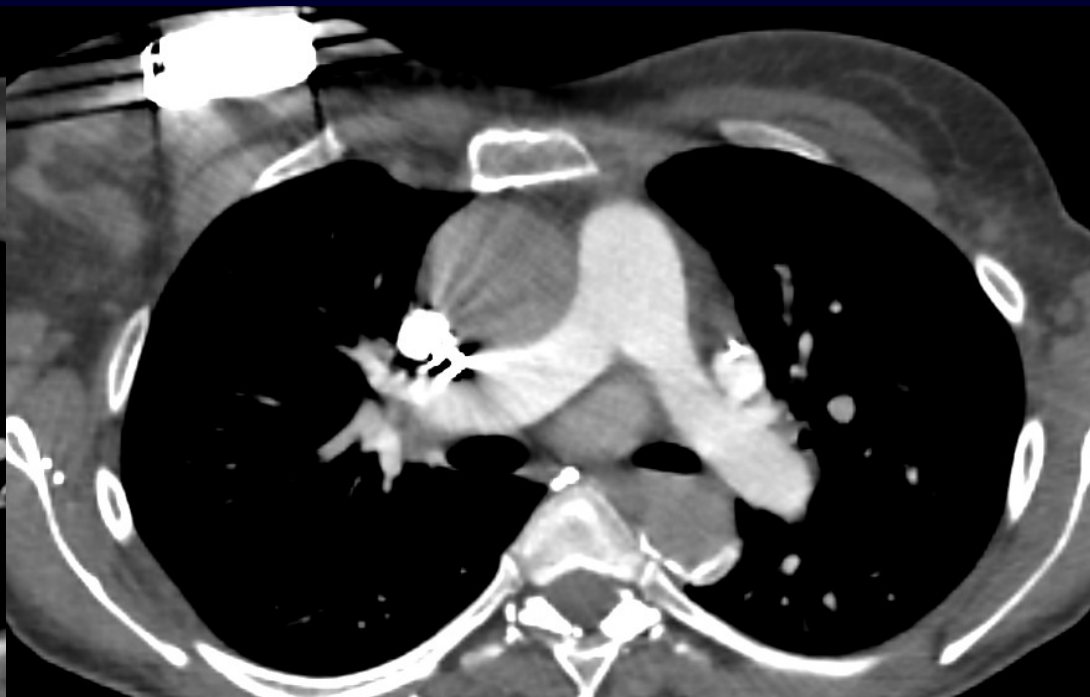

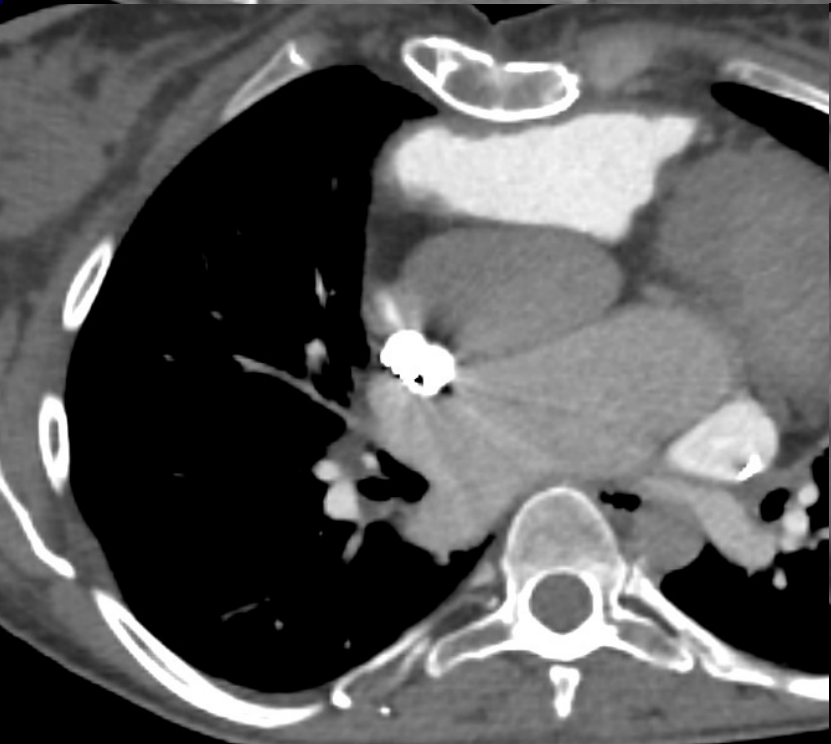

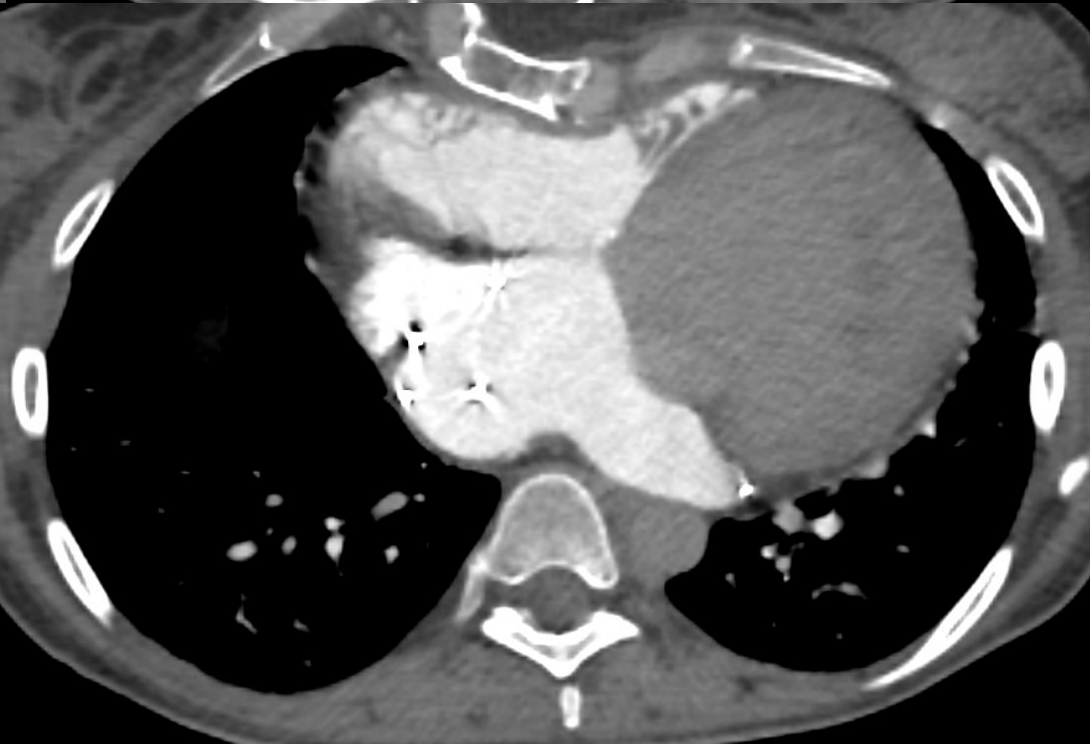

Desc. série : MPR - TA ARTERIEL/AP PORTAL

<5>



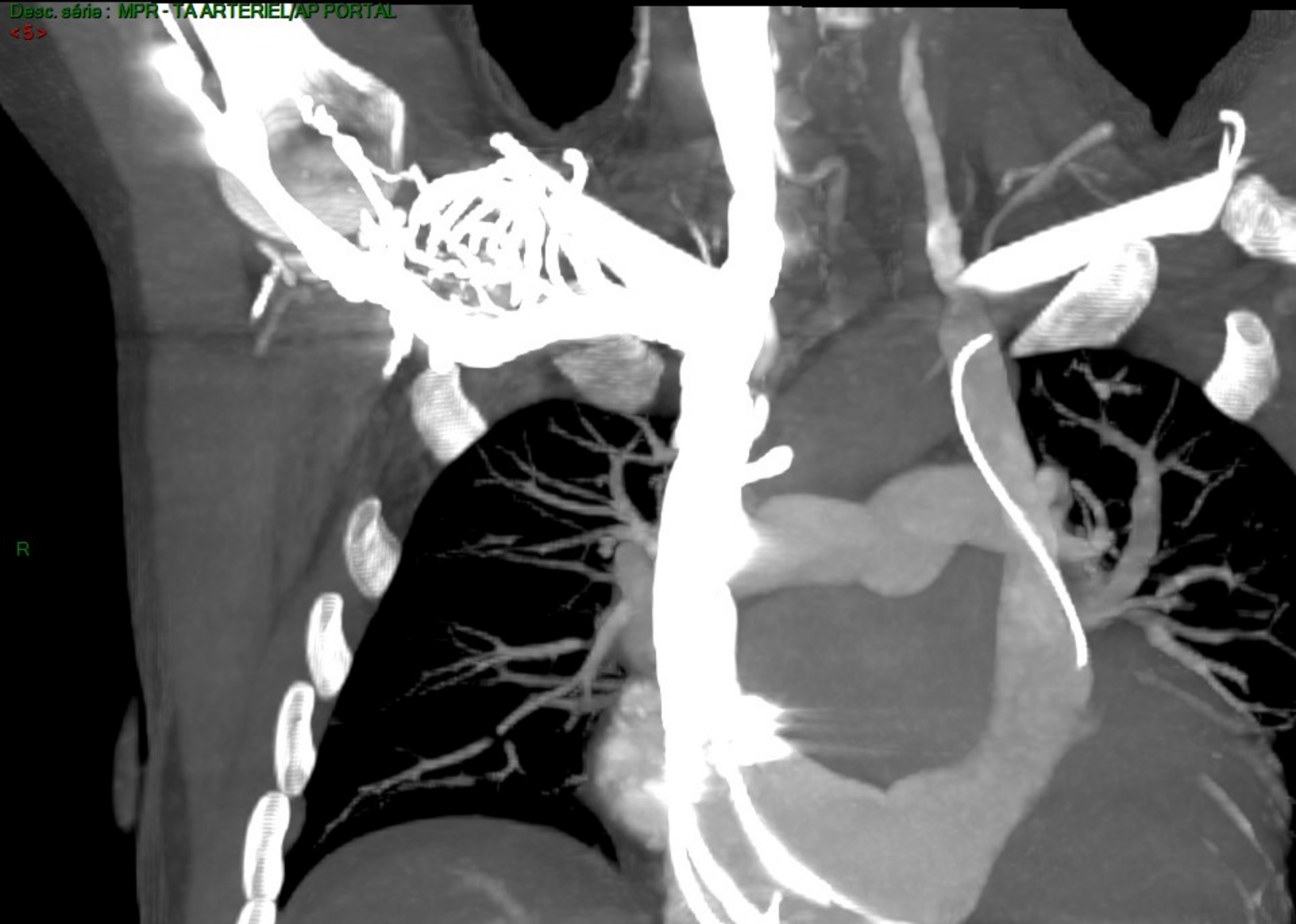

R



Diagnostic

Double Veine Cave Supérieure