



J.BERJAUD

J . GIRON – P . FAJADET

H, 28 ans

Crachats (petits)hémoptoiques

Migrant

RT



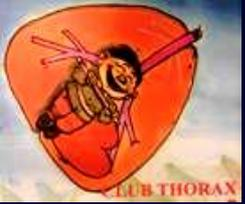

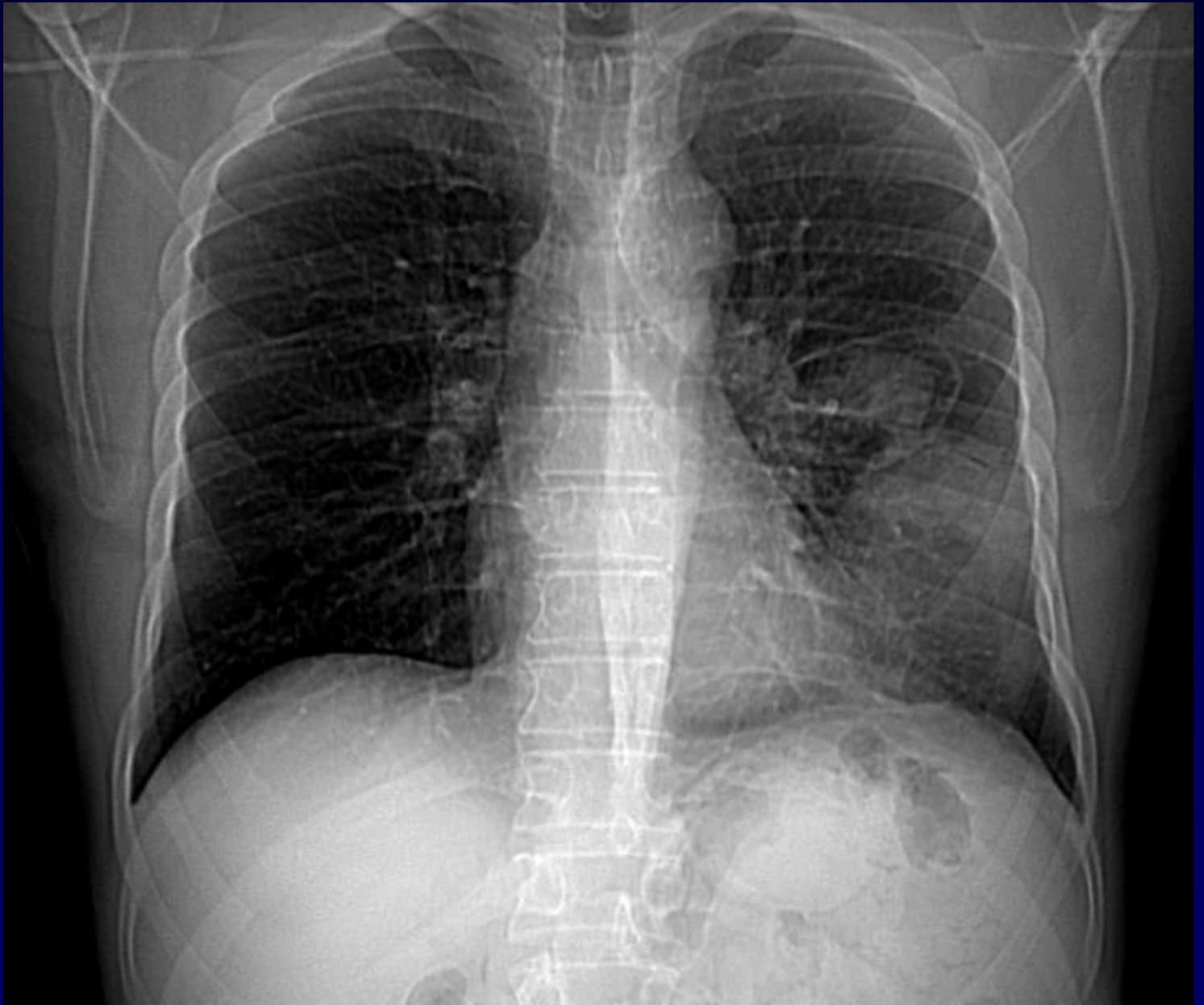

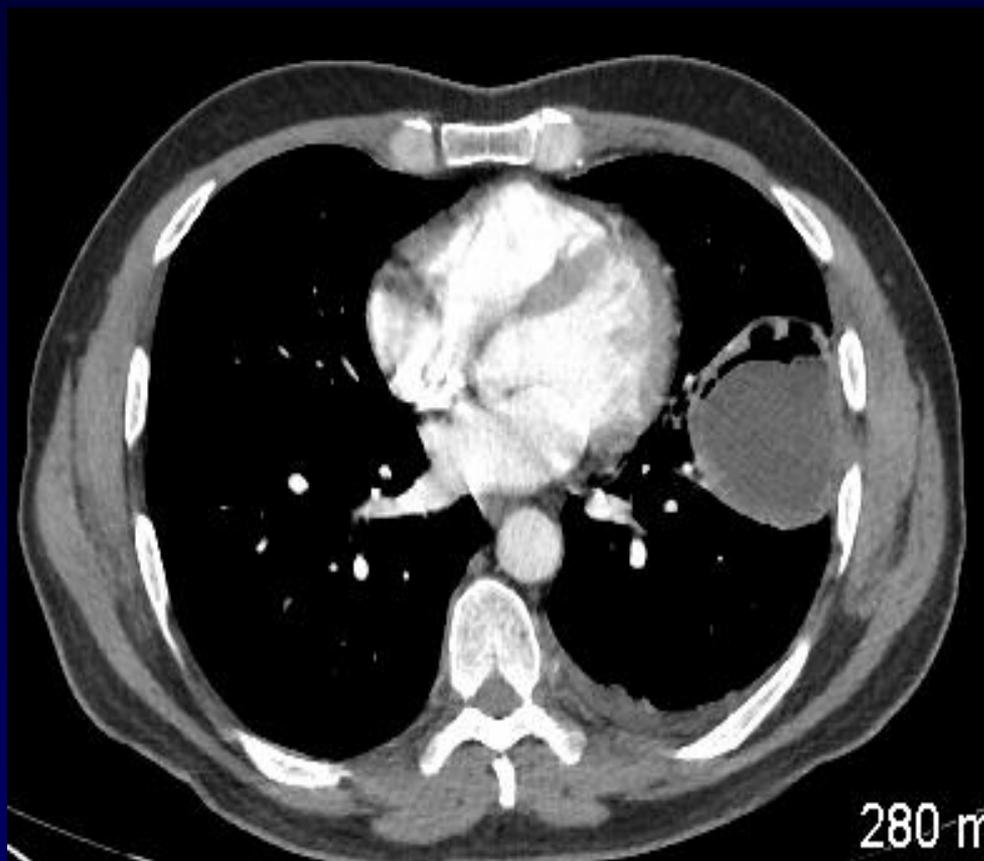

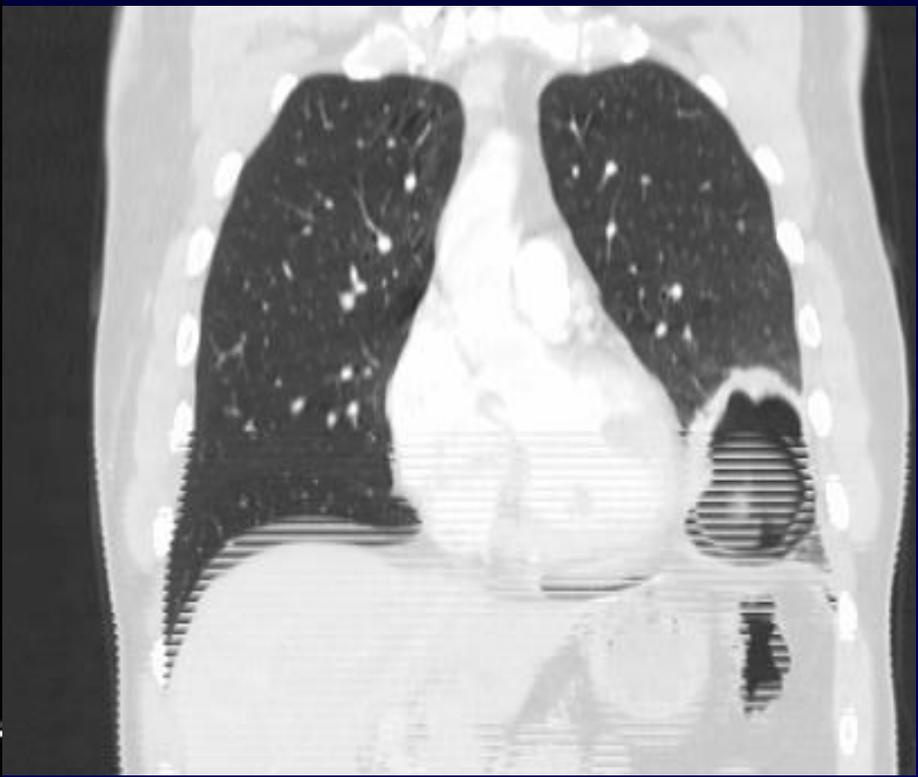

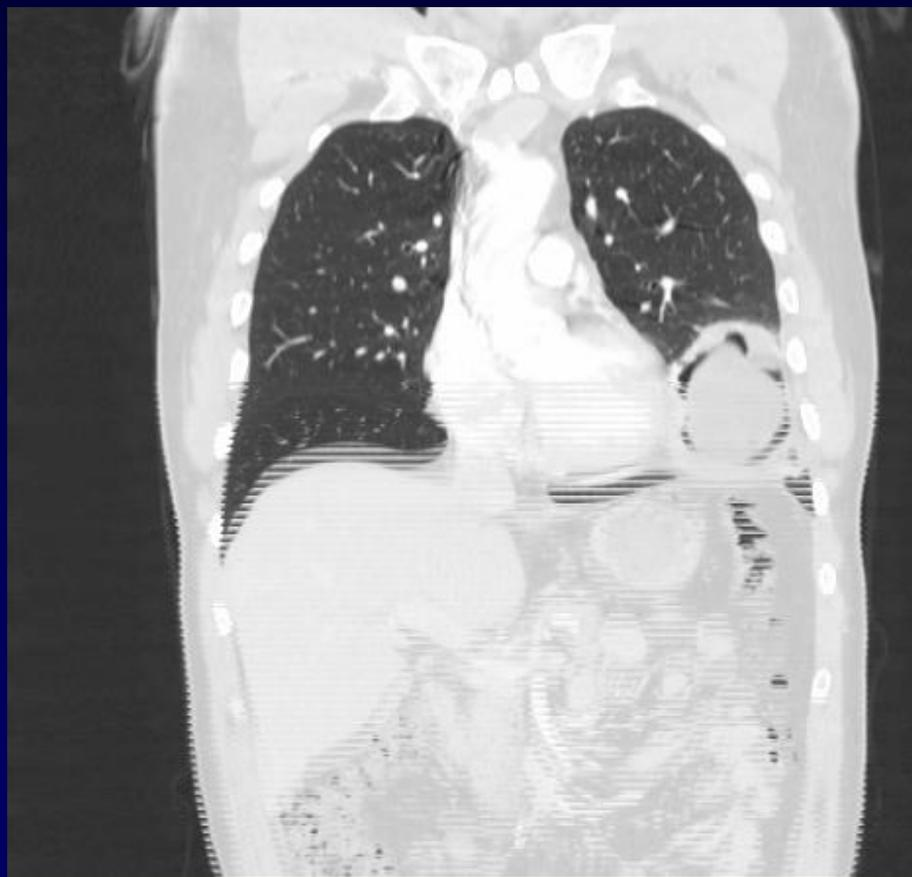

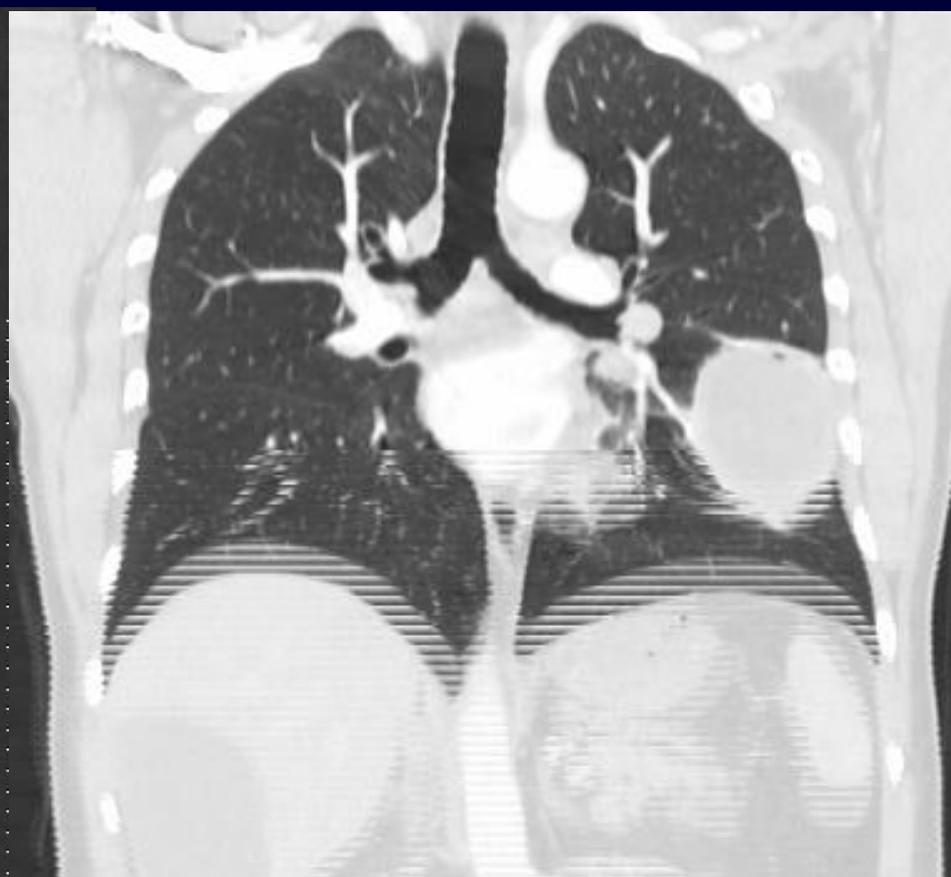

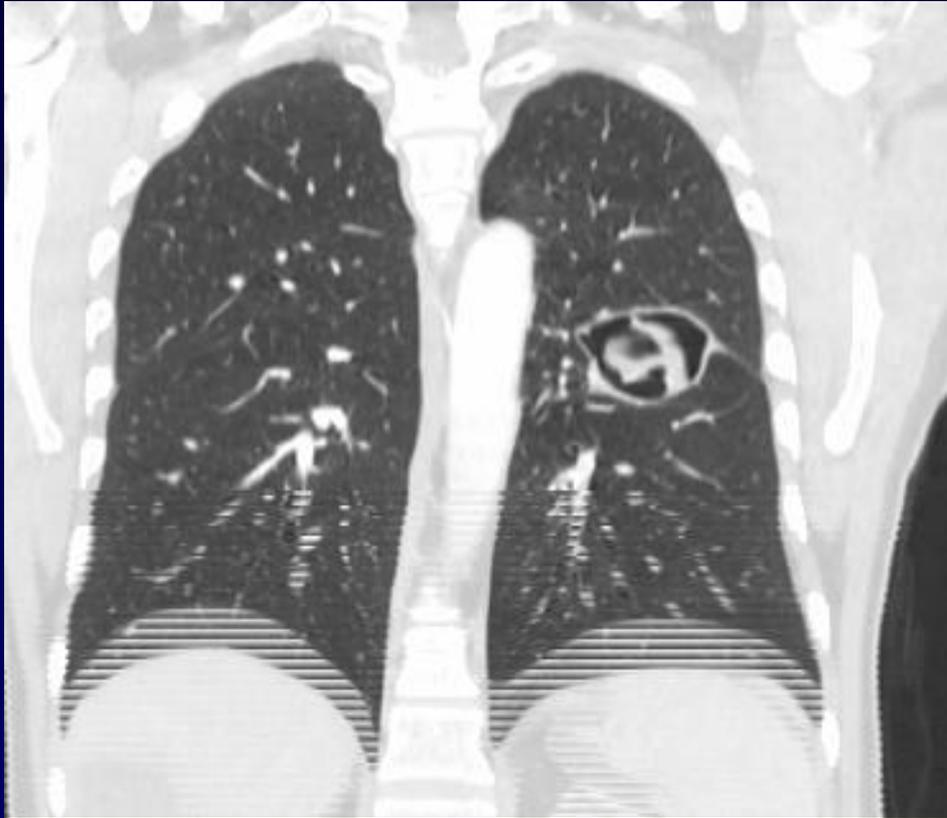

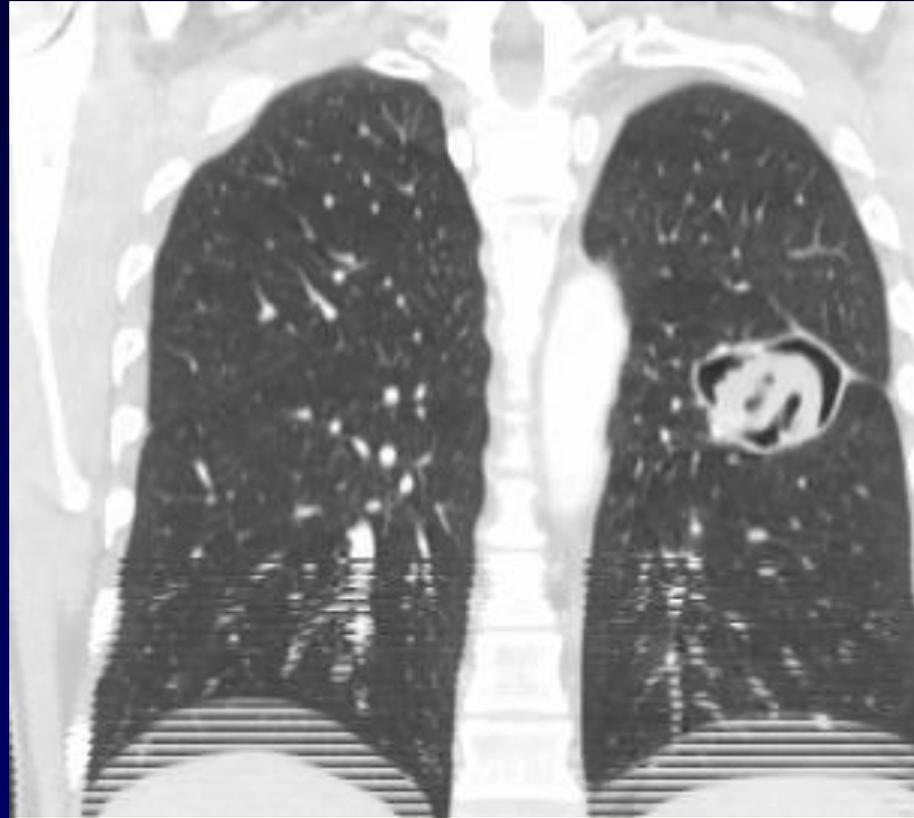

ATTEINTE HEPATIQUE associée





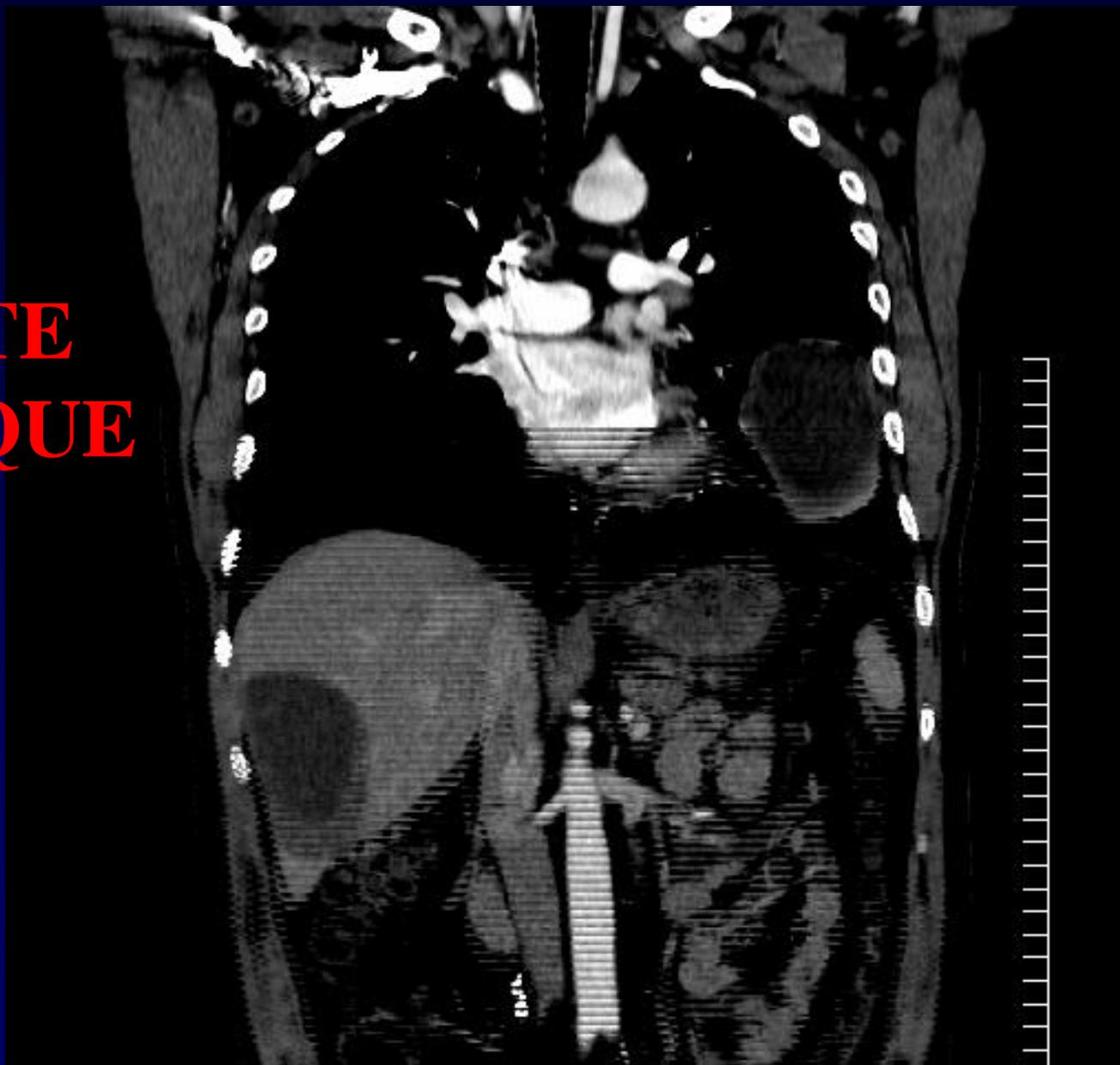

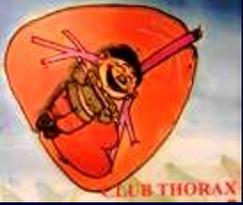

eDDIAGNOSTIC :

Hydatidose Hépato –Pulmonaire
Imagerie typique et Sérol positive

Opéré avec succès (double segmentectomie)
pour ce qui est du poumon
...Foie à venir ...