



Alexis Lacout

Femme de 28 ans

Gêne cervicale



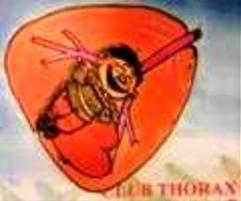

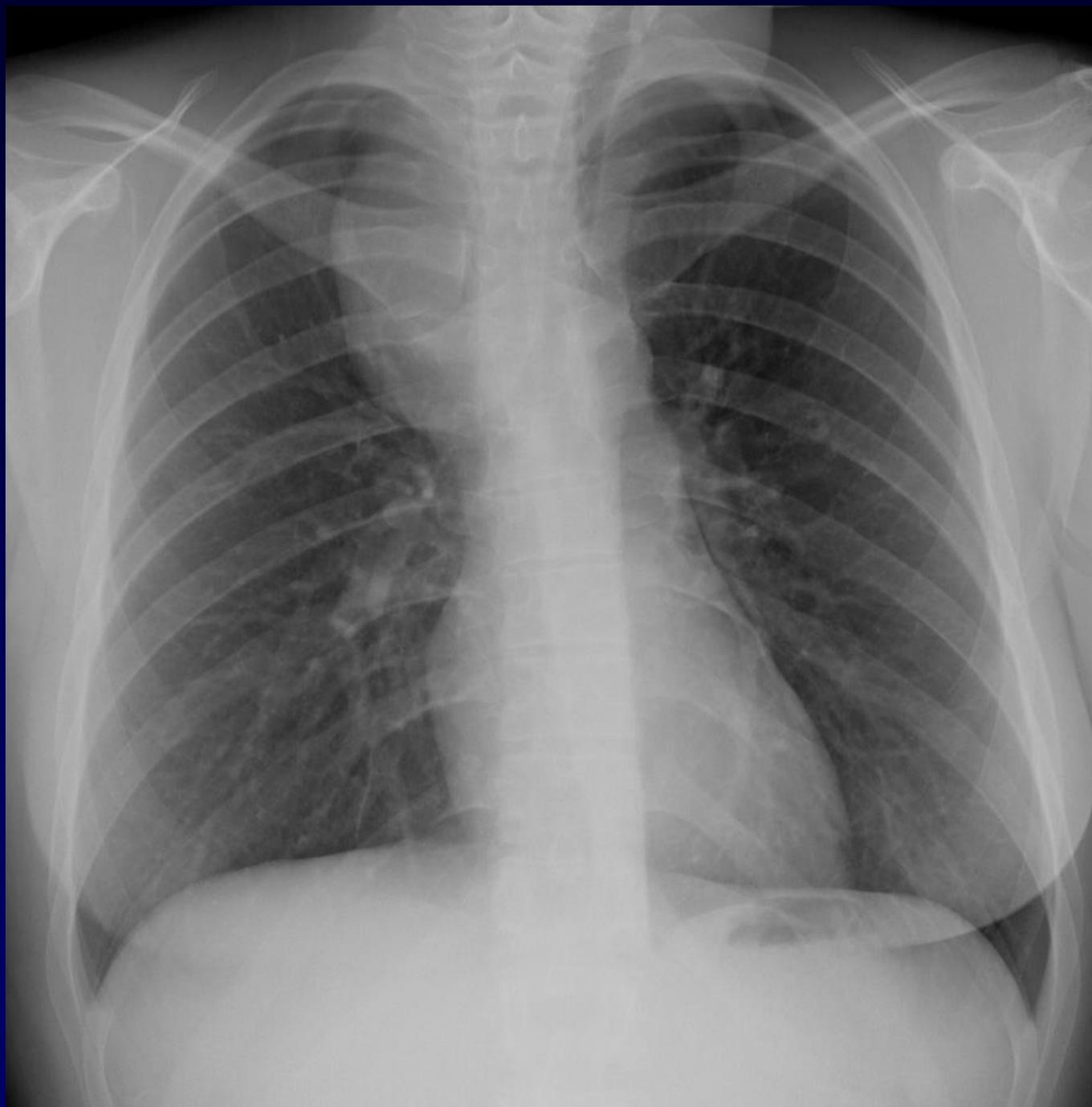

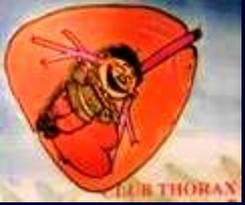

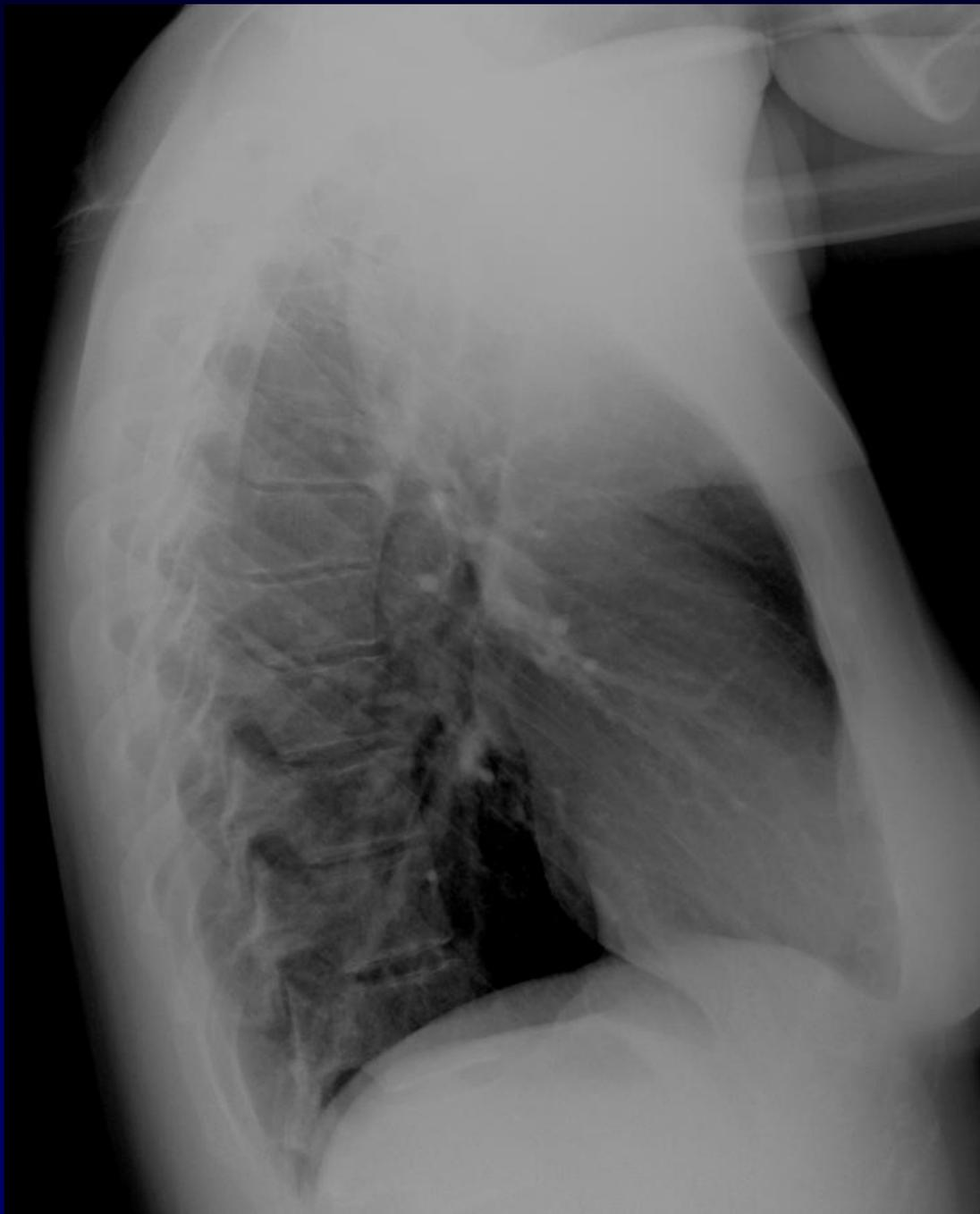

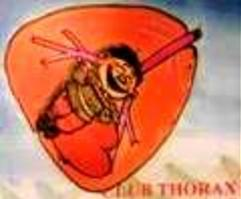

B RES-B G 6/8
P 44mm XV C1
PRC 15/1/2 PRS 6
PST 1 C 3



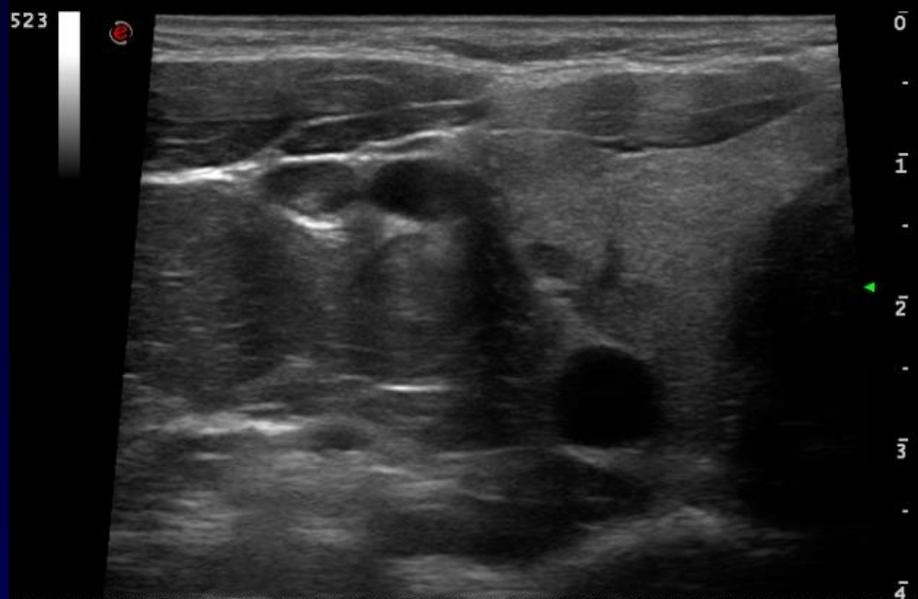

B RES-H G ---
P 37mm XV C1
PRC 15/1/2 PRS 6
PST 1 C 3



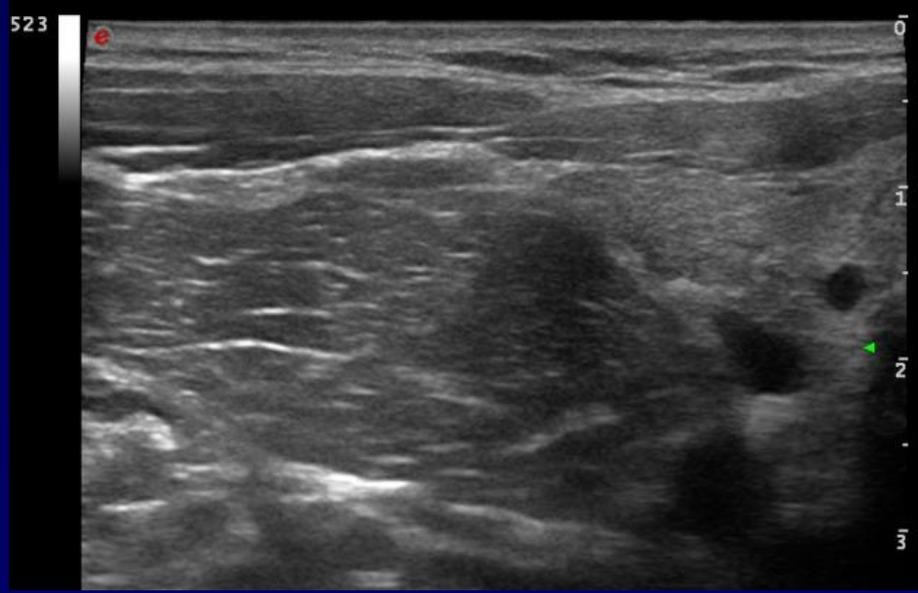

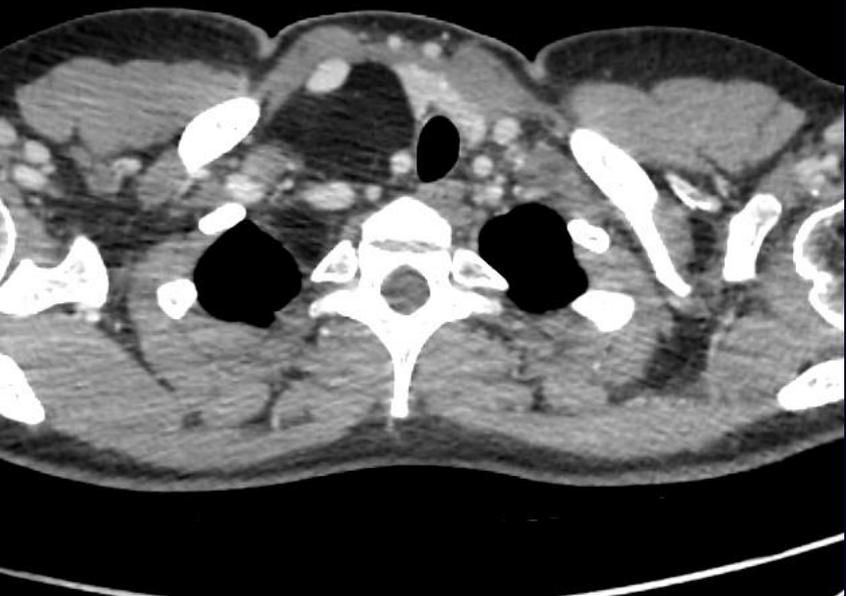

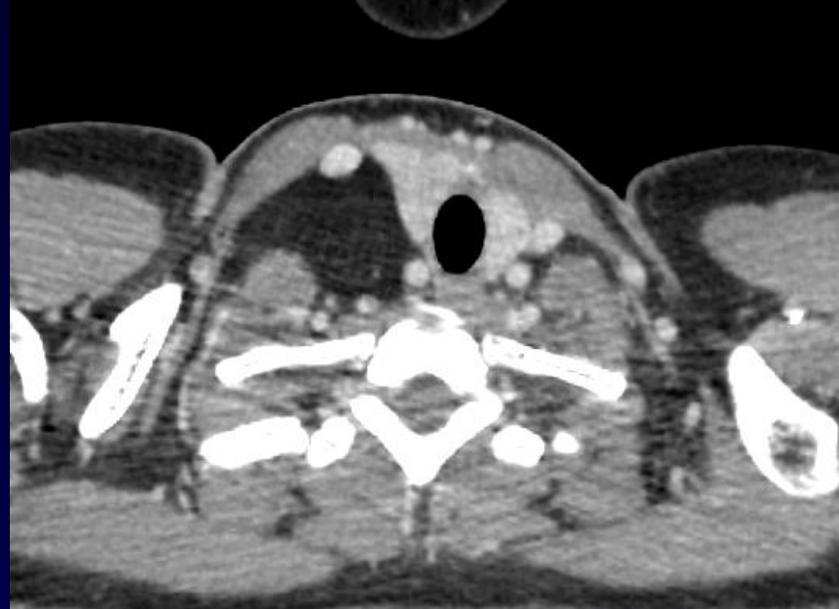

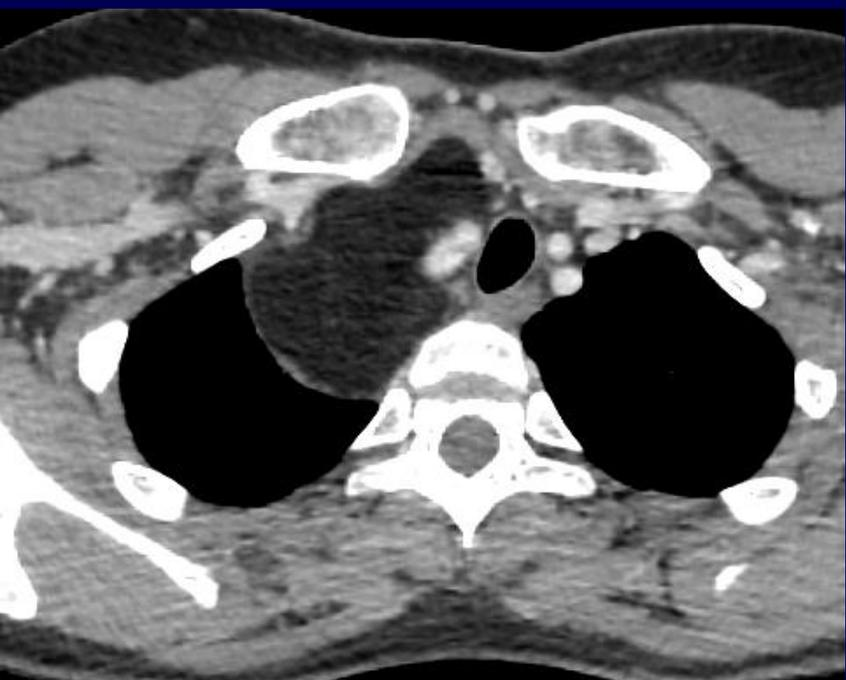

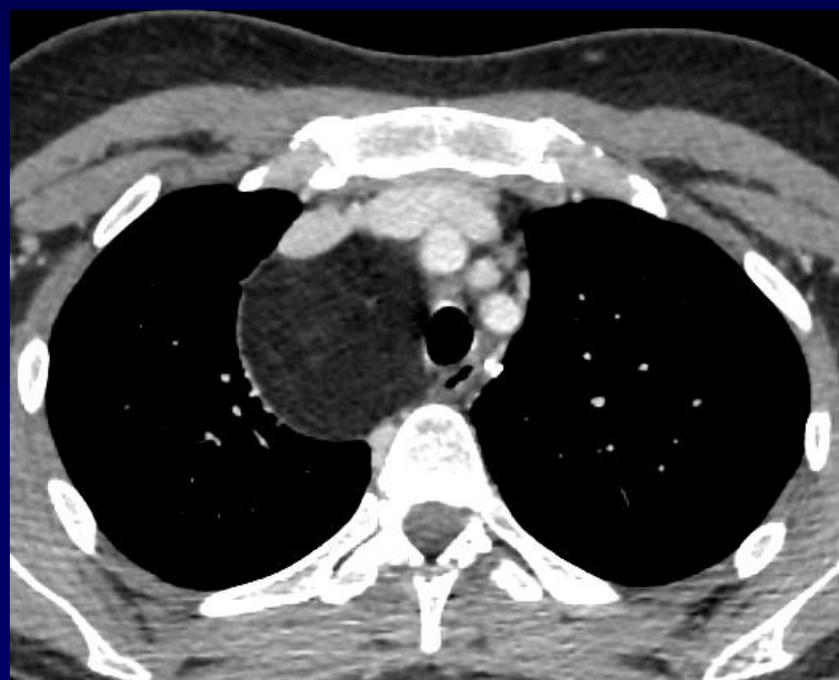

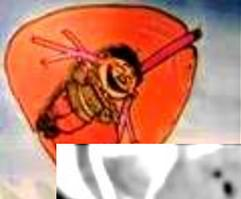

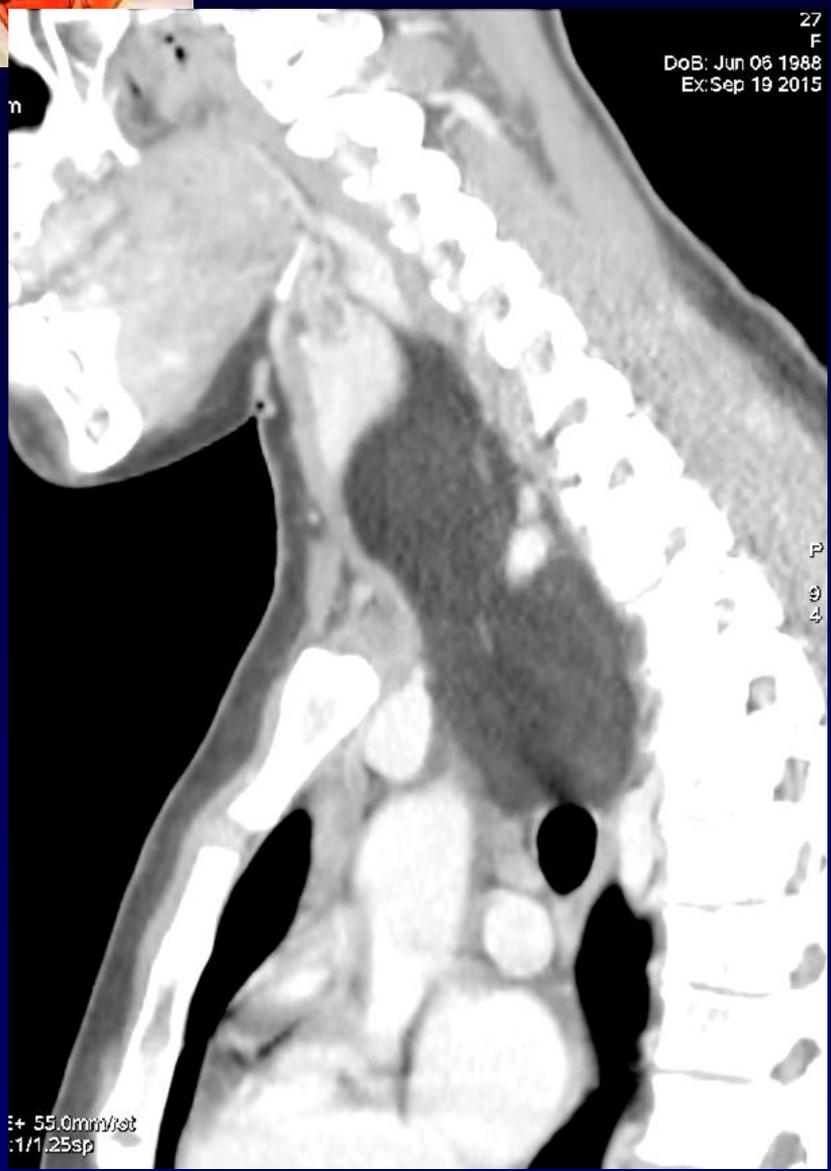

27
F
DoB: Jun 06 1988
Ex: Sep 19 2015

P
9
4

55.0mm/rot
1/1.25sp



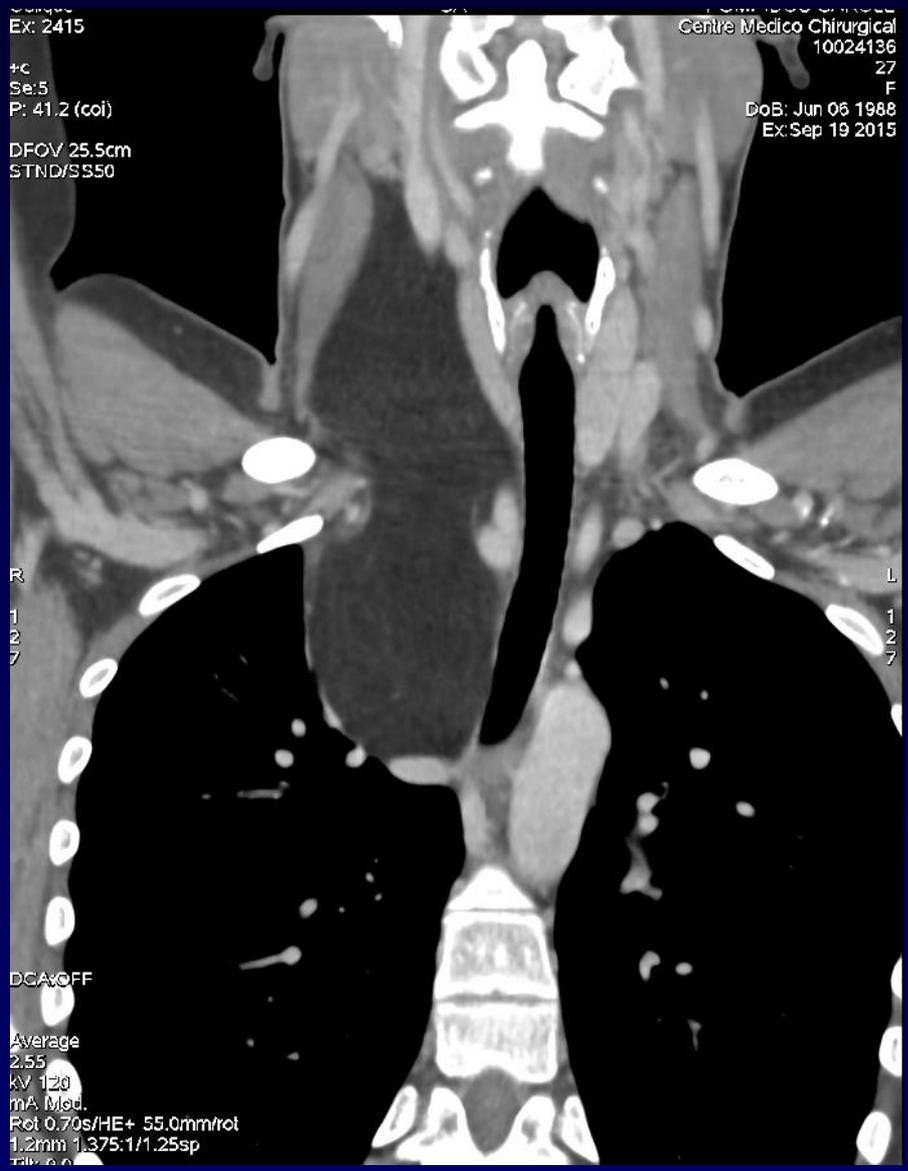

Ex: 2415
+c
Se: 5
P: 41.2 (col)
DFOV 25.5cm
STND/SS50
Centre Medico Chirurgica
10024136
27
F
DoB: Jun 06 1988
Ex: Sep 19 2015

R
1
2
7

L
1
2
7

DCA:OFF

Average
2.55
kV 120
mA Med.
Rot 0.70s/HE+ 55.0mm/rot
1.2mm 1.375:1/1.25sp



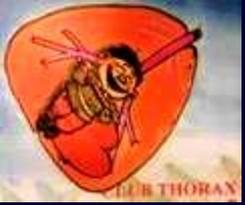

Diagnostic ?



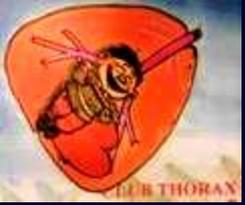

Lipome ou liposarcome (localisation, évolutivité) de bas grade cervico-médiastinal

