



Dossier 2

J-GIRON P-FAJADET

Homme de 73 ans

Clinique : AEG ...

TDM - TAP



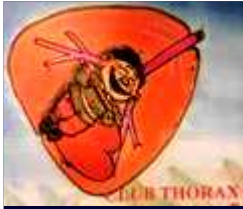

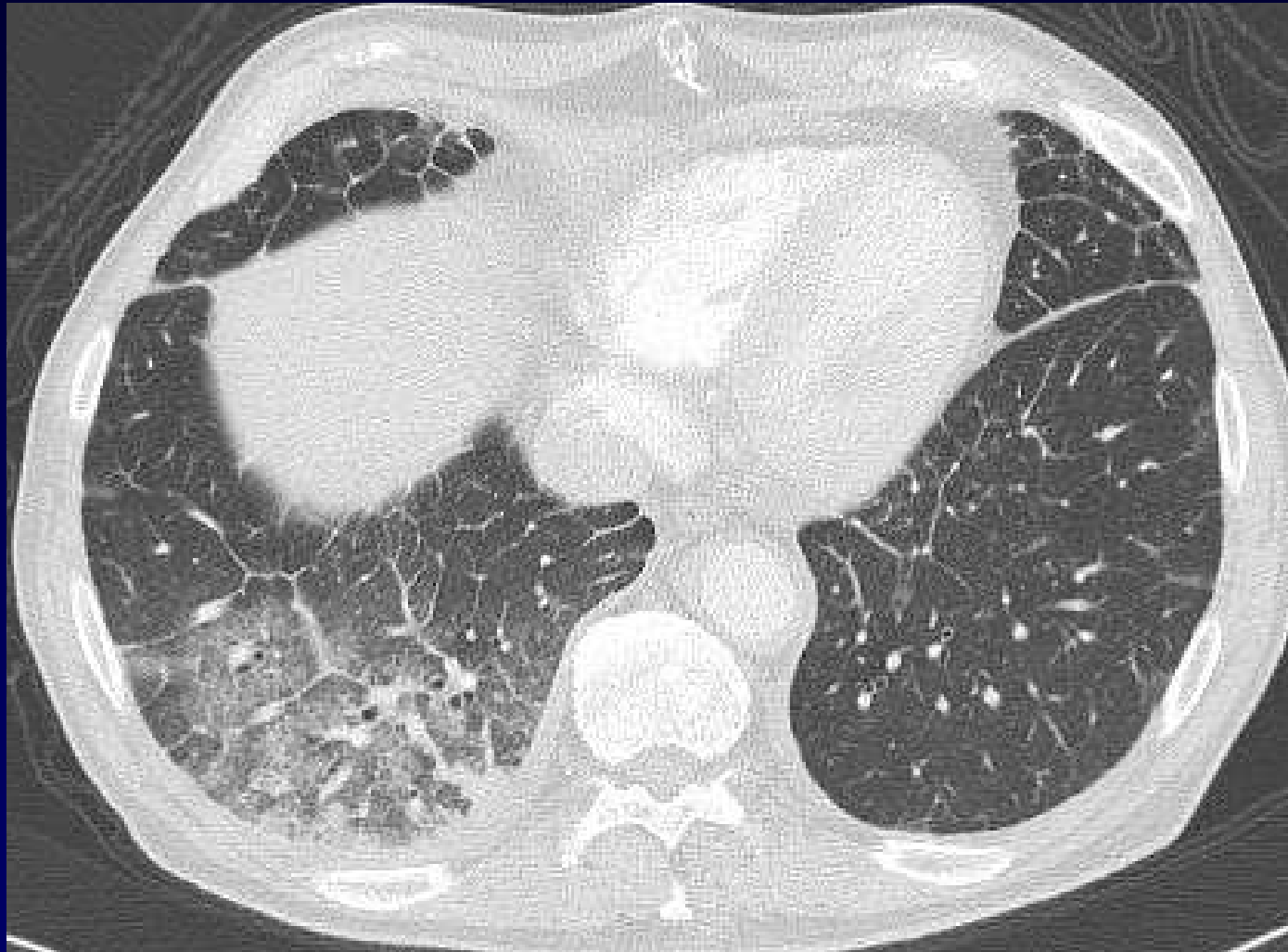

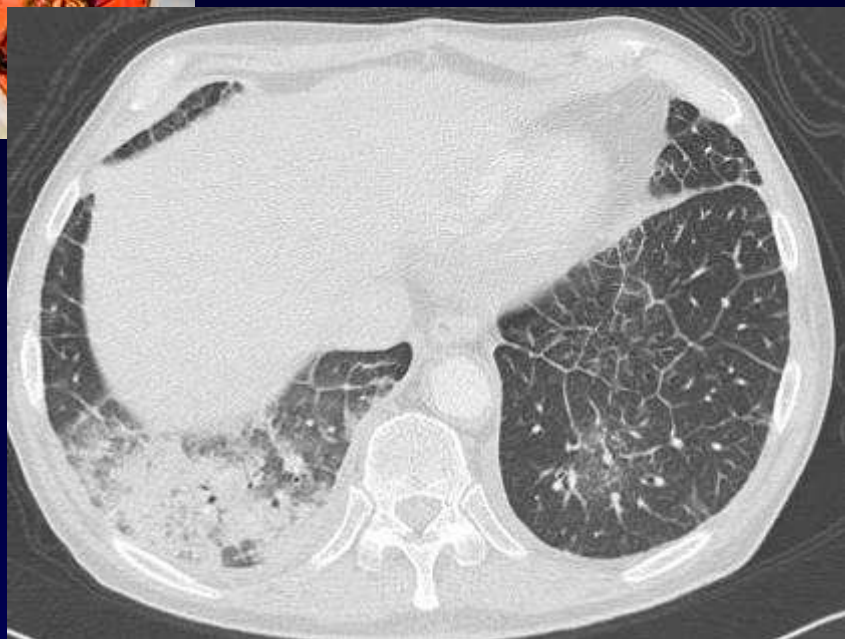

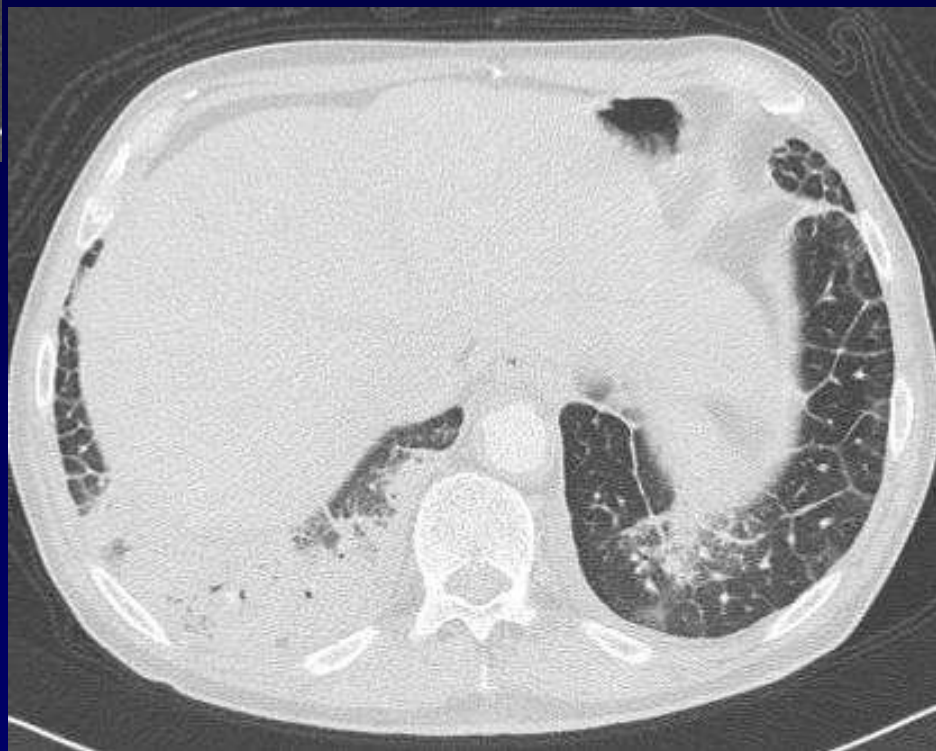

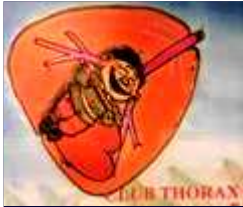

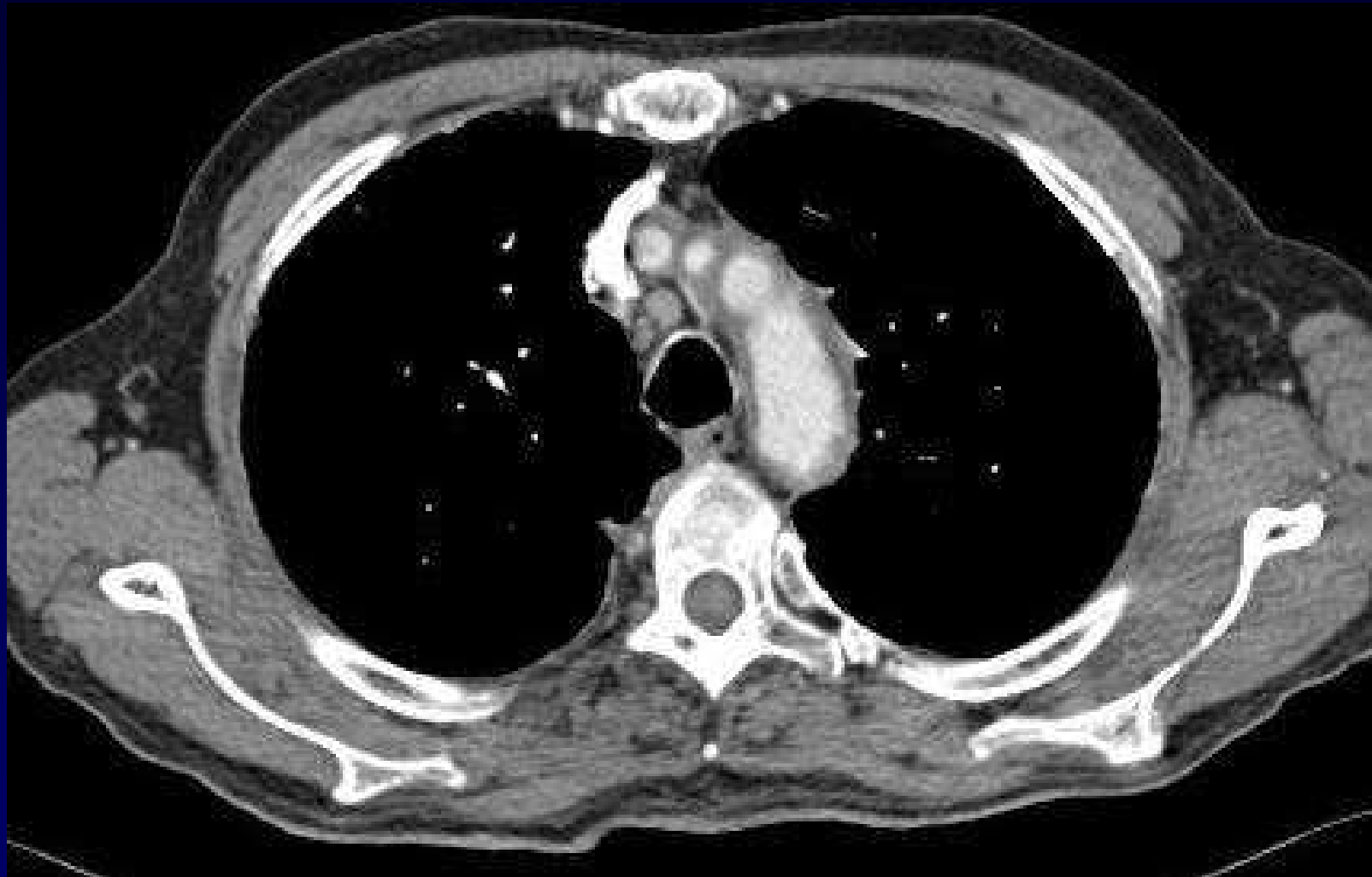

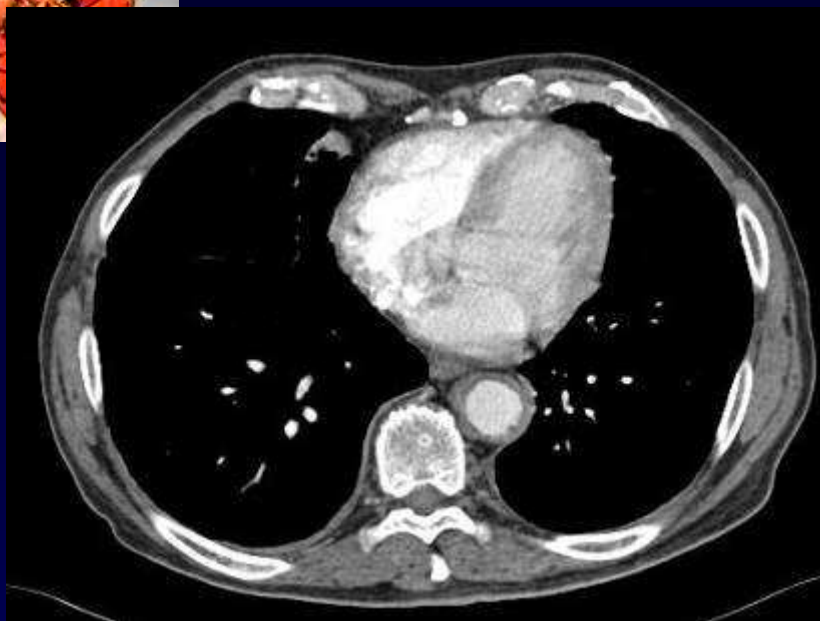

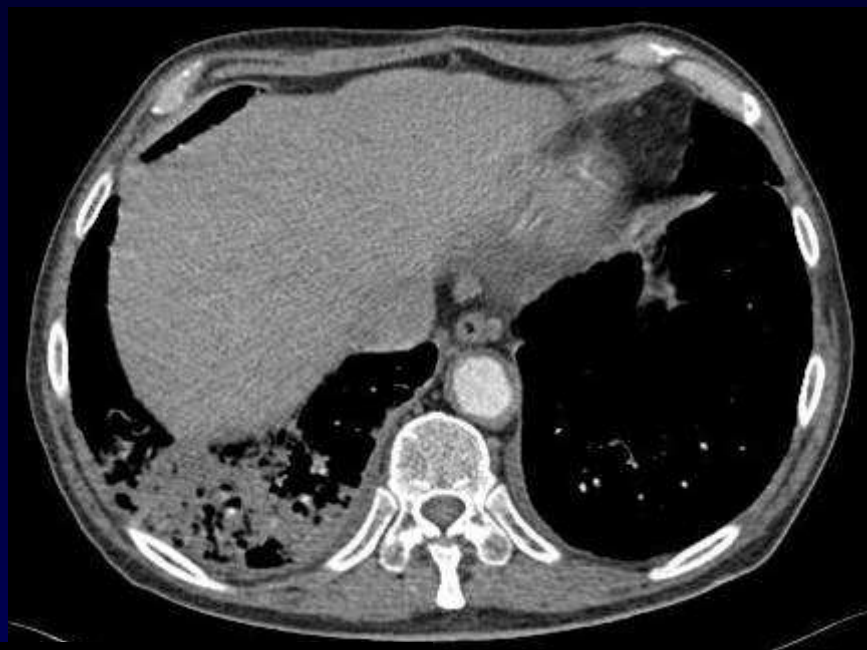

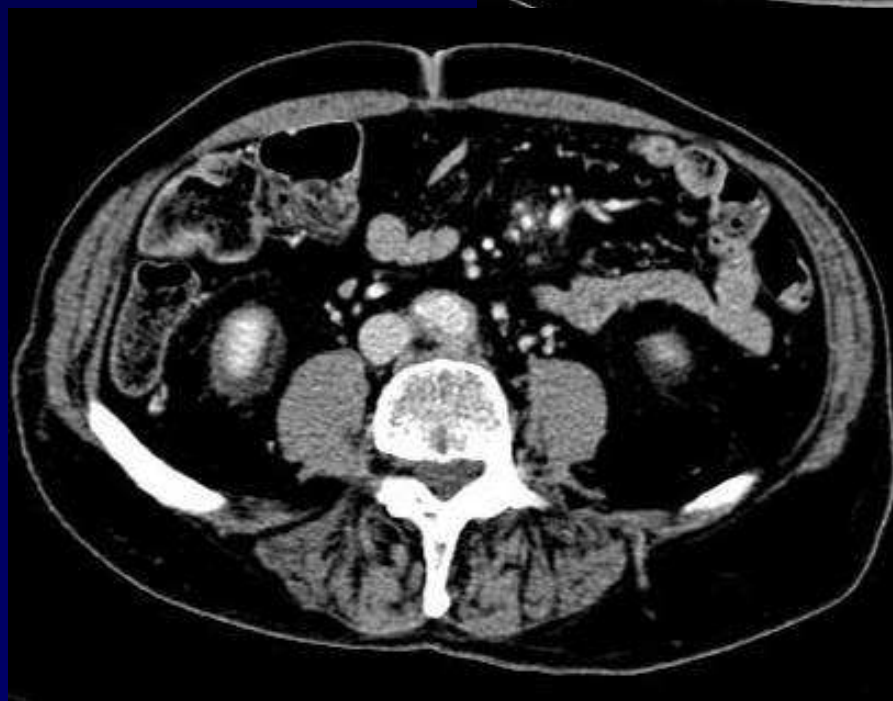

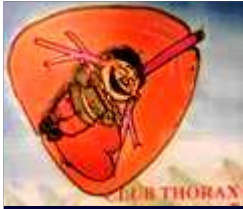

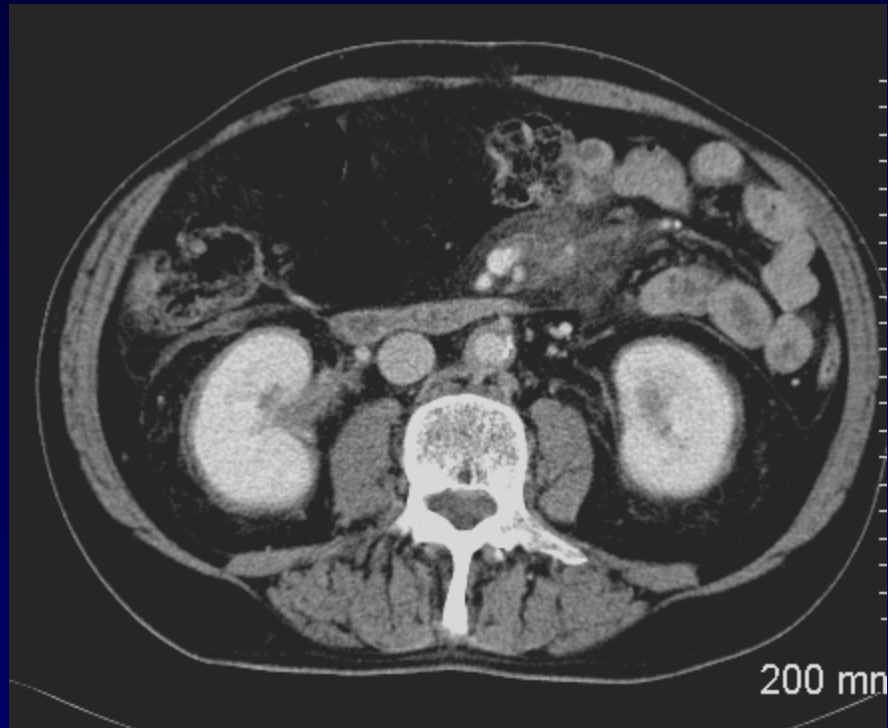

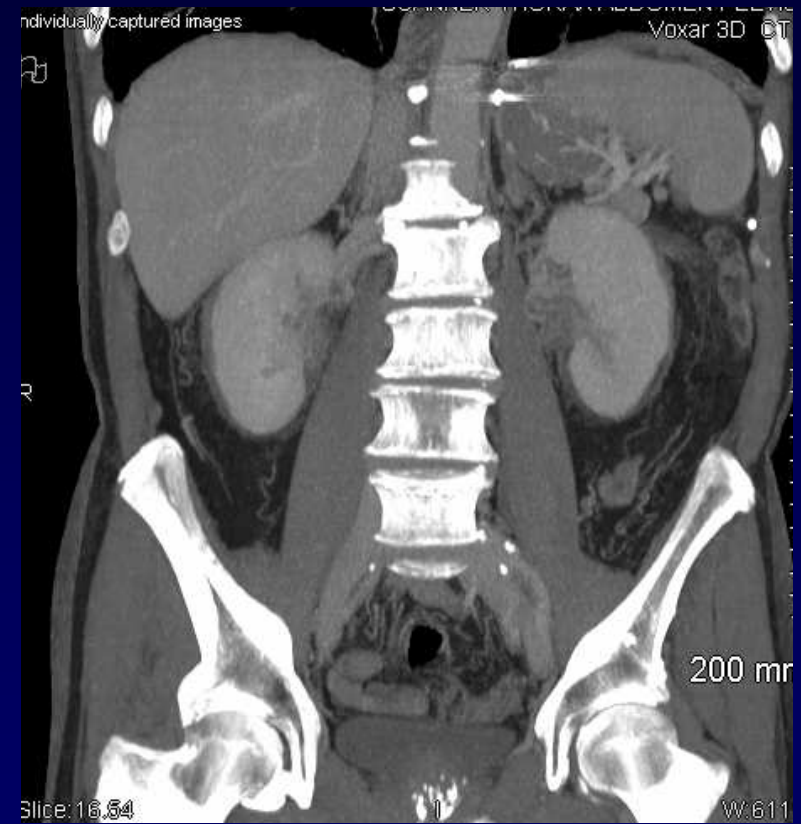

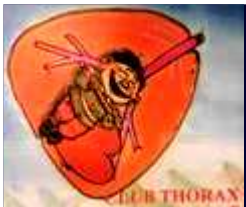

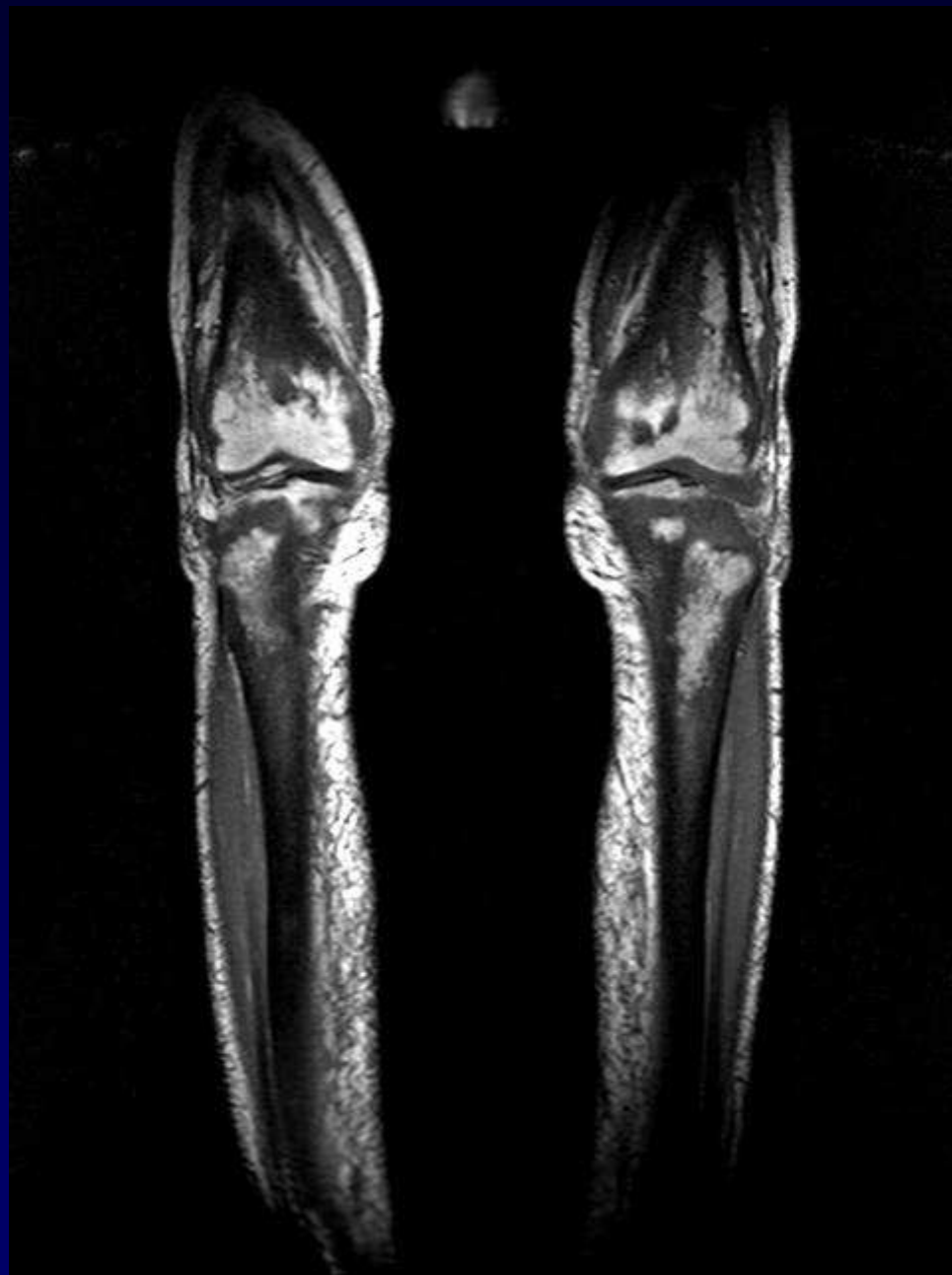

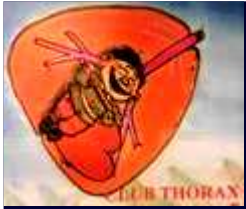

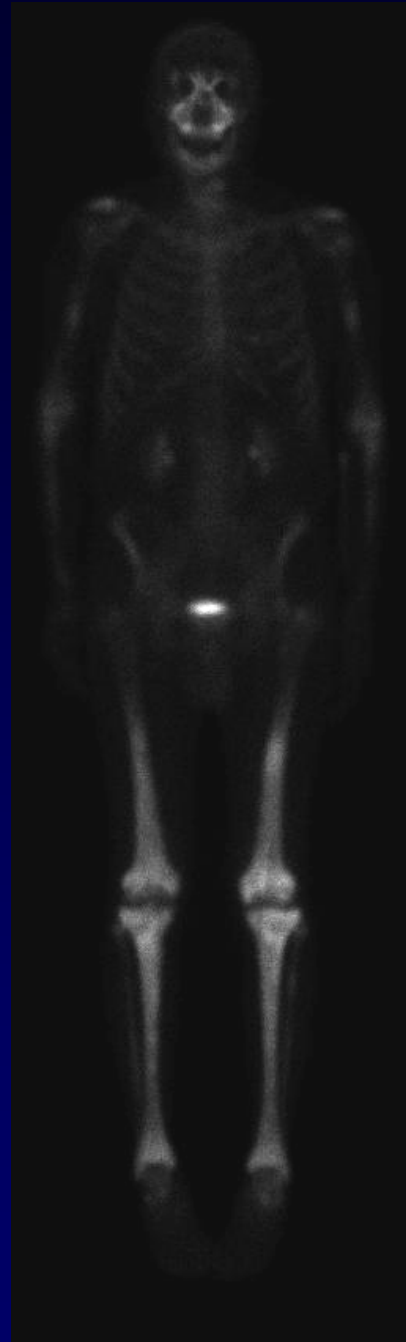

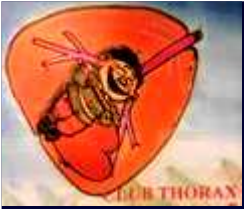

Diagnostic ?

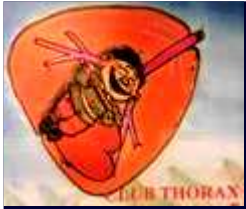

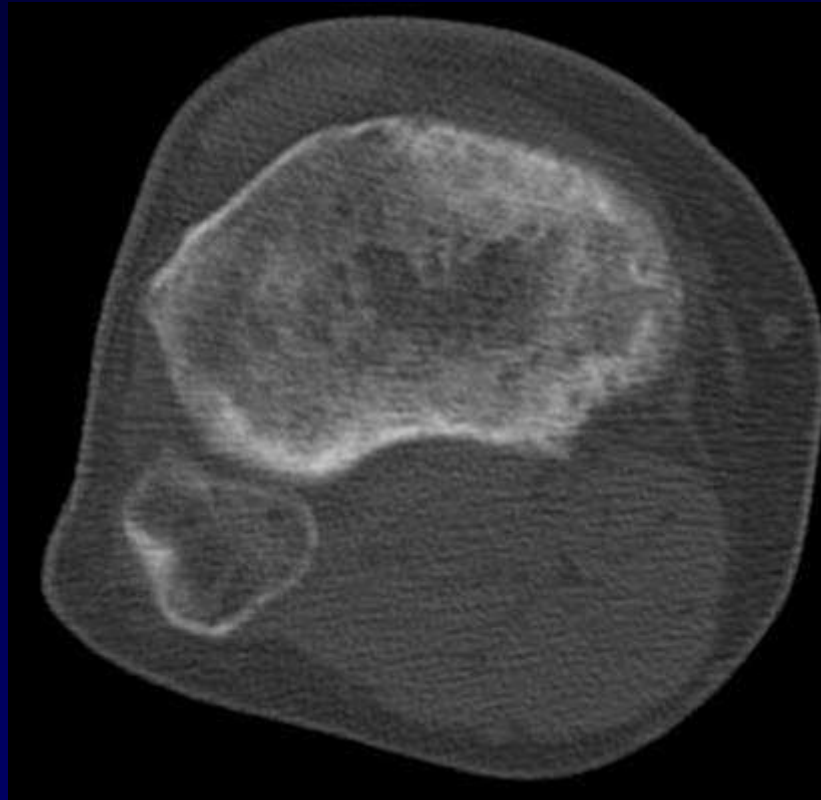

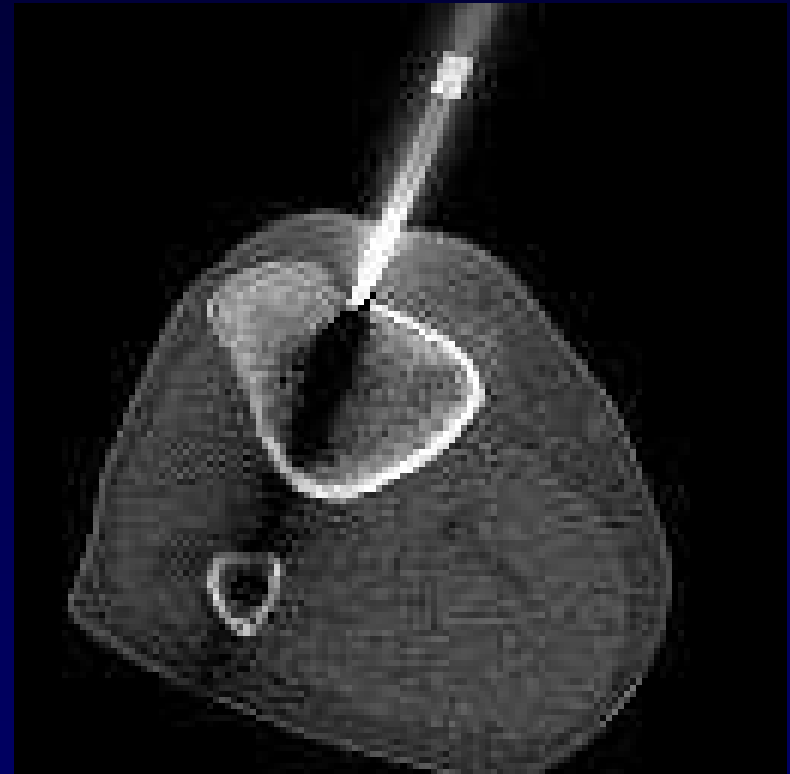

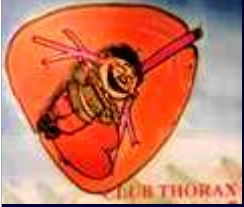

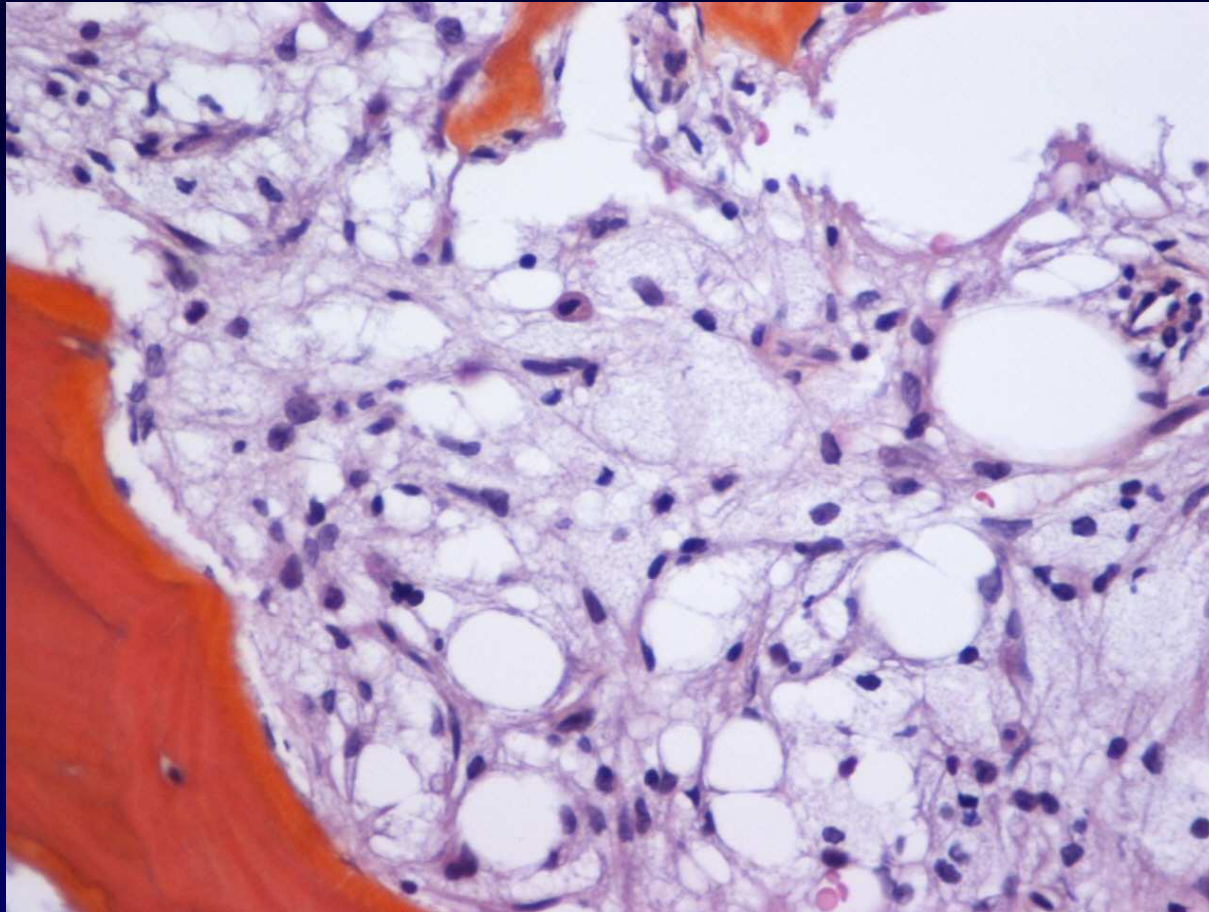

Macrophages spumeux x 40



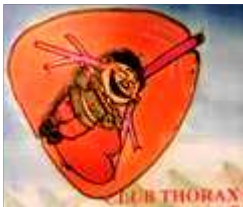

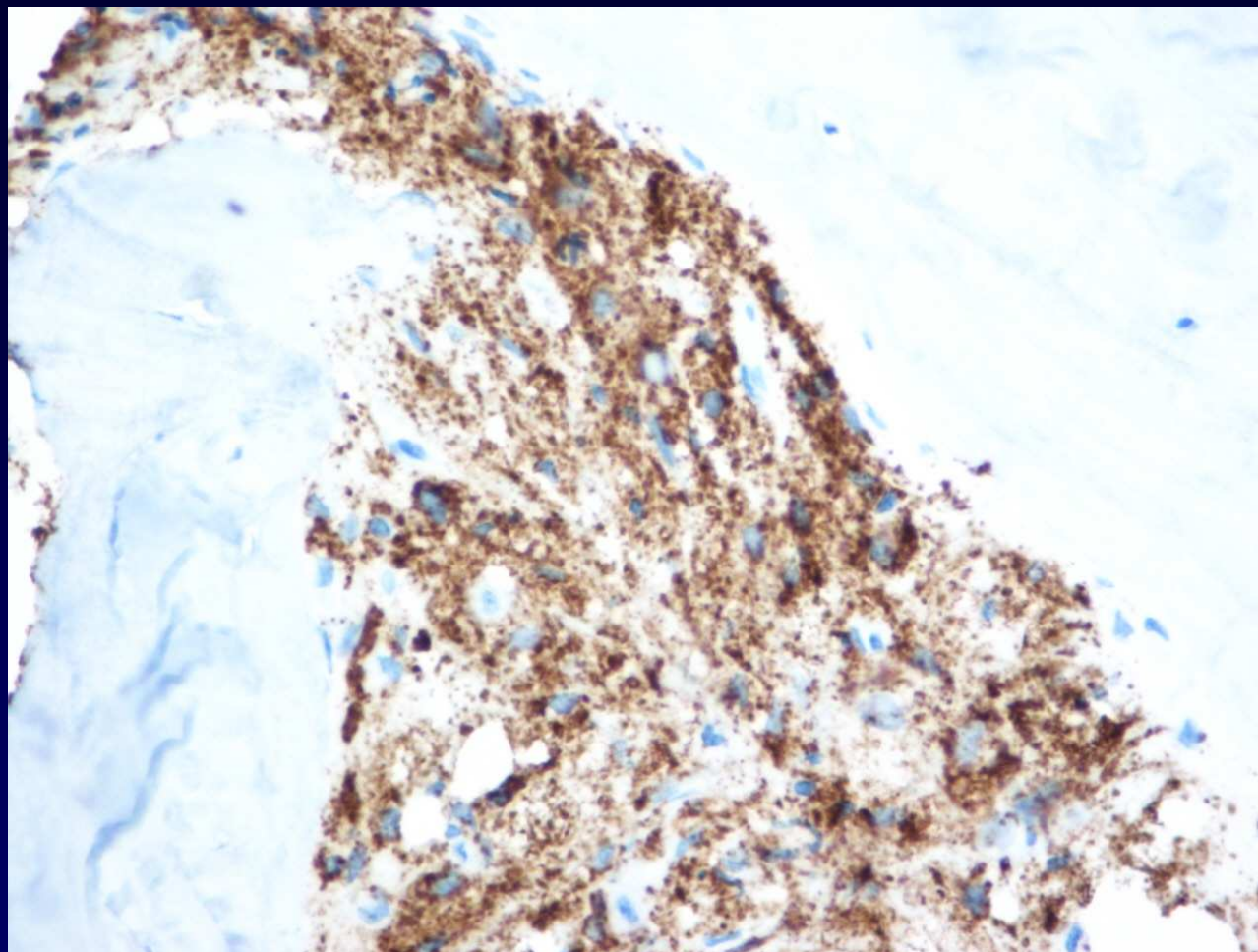

Marquage CD 68 +



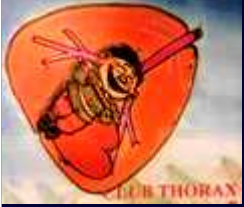

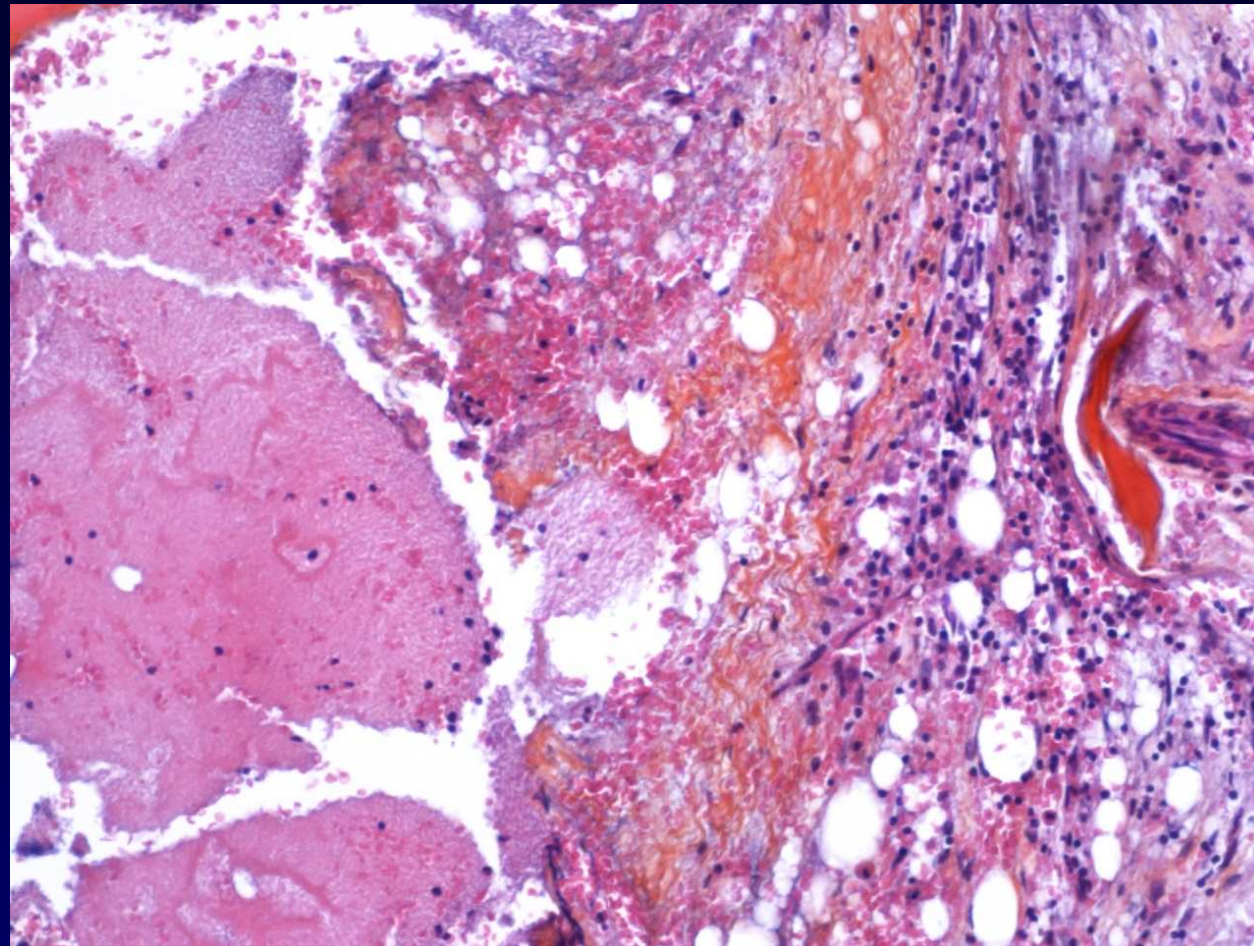

**Infiltrat inflammatoire
Lymphocytes et plasmocytes**



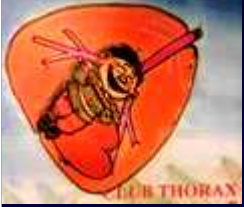

Diagnostic

Maladie d' ERDHEIM-CHESTER

Codage : Poumon – Cardiovasculaire - Inflammatoire



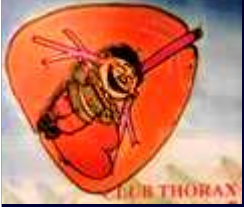

Diagnostic

Pneumopathie infiltrative septale

Aortite

Reins « chevelus »

Membres inf: RX, IRM, TDM, Biopsie

Scinti- os (Tc 99) : Typique



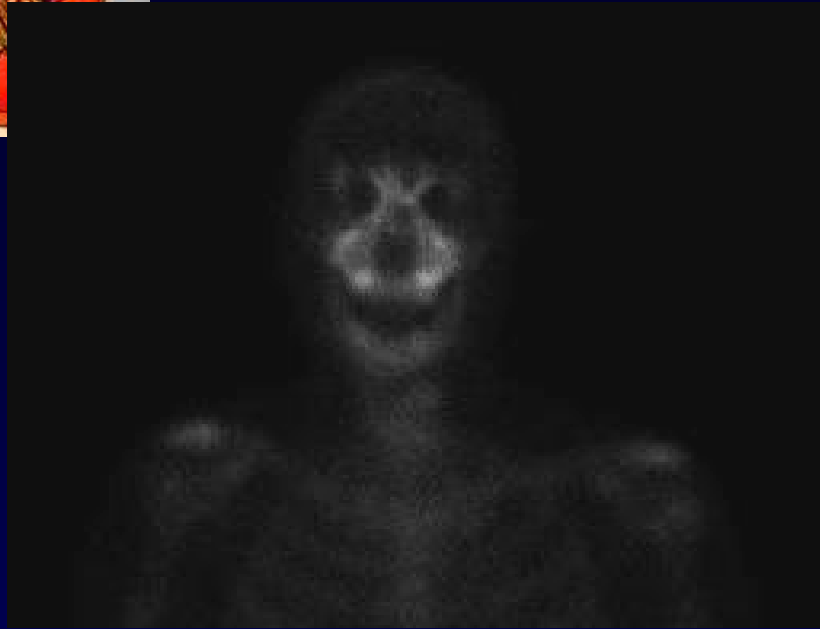

Hyperfixation bipolaire typique
Massif facial et membres inf.





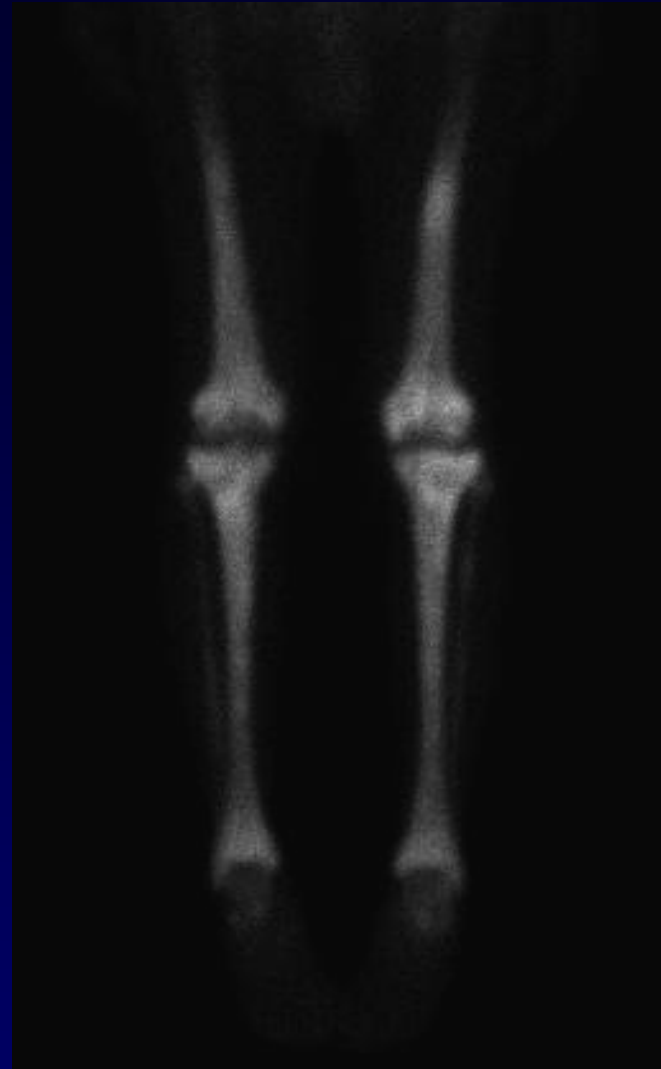

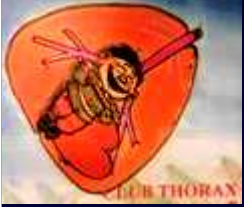

Evolution – Discussion

**Depuis 5 ans : Diabète insipide connu, stent
coronaire...Diagnostic non fait...**

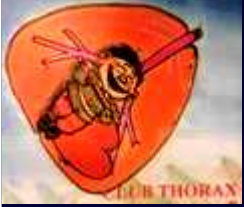

Maladie d' ERDHEIM-CHESTER

Maladie rare

= HISTIOCYTOSE non – Langerhansienne

Multi-organes dont atteinte osseuse typique
orbite, péricarde, péri-aorte, péri-rein...et
parenchyme pulmonaire septal...



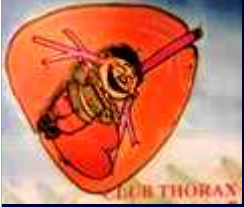

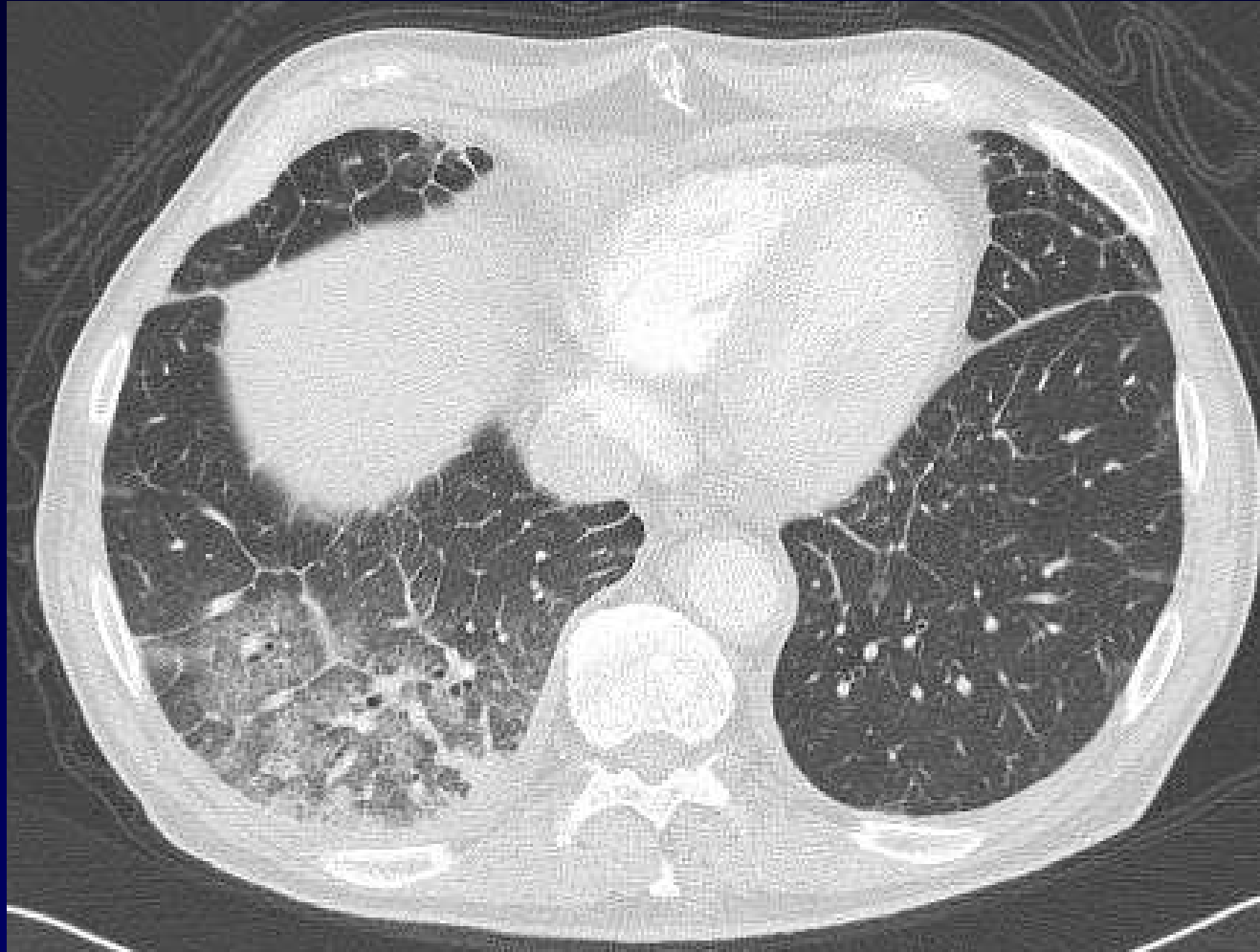

Epaississement septal dû à la maladie
Surinfection lobaire inférieure droite



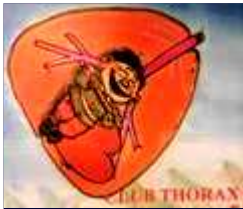

Références

Wolters Kluwer Health | OvidSP

Résultats de la recherche en cours | Page principale | ξ
 Pour vos questions sur l'interface OVID... | Display Knowledge
 Base | Aide | Déconnexion

Enregistrer le texte de l'article | Envoyer le texte de l'article par courrier électronique | Aperçu avant
 impression | Compte PayPerView | Afficher le panier

Texte intégral

Wolters Kluwer Health | Lippincott Williams & Wilkins

The American Journal of Surgical Pathology

Erdheim-Chester Disease: Clinical, Radiologic, and Histopathologic Findings in Five Patients with Interstitial Lung Disease

Auteurs(s) : Egan, A. J. Matthew M.B.B.S.; Boardman, Lisa A. M.D.; Tazelaar, Henry D. M.D.; Swensen, Stephen J. M.D.; Jett, James R. M.D.; Yousem, Samuel A. M.D.; Myers, Jeffrey L. M.D.

Numéro : Volume 23(1), January 1999, pp 17-26

Type de publication : [Original Articles]

ISSN : 0147-5185
 Accès : 00000478-199901000-00002
 Envoyer un lien par email
 Trouver des articles citant cette référence
 e Sommaire

Respirology (2005) 10, 389-392

CASE REPORT

Pulmonary involvement in Erdheim-Chester disease

JAE H. CHUNG,¹ MOO S. PARK,² DONG H. SHIN,^{3,5} KYU O. CHOE,⁴ SE K. KIM,^{2,5} JOON CHANG,^{2,5}
 SUNG K. KIM^{2,5} AND YOUNG S. KIM^{2,5}

¹Department of Internal Medicine, Kivandong University College of Medicine, Myungji Hospital, Koyang, and Departments of ²Internal Medicine, ³Pathology, ⁴Radiology and ⁵The Institute of Chest Diseases, Yonsei University College of Medicine, Seoul, Korea

Pulmonary involvement in Erdheim-Chester disease

CHUNG JH, PARK MS, SHIN DH, CHOE KO, KIM SK, CHANG J, KIM SK, KIM YS. *Respirology* 2005;



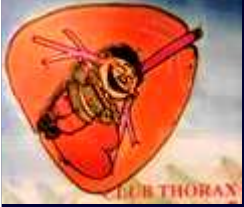

Biblio

- Murray D, Marshall M, England E, Mander J, Chakera TMH. Erdheim-Chester Disease Clinical. Radiology. (2001) 56: 481-484.
- Leluc O, André M, Marciano S, Lafforgue P, Rossi D, JM Bartoli. Complications Rétropéritonéales d'une maladie de Chester-Herdeim. Journal de radiologie 2001; 82: 580-582.
- Colin P, Ballereau C, Lambert M, Lemaitre L, Leroy X, Biserte J. (2008). Retroperitoneal infiltration as the first sign of Erdheim-Chester disease. International Journal of Urology 15 (5) , 455–456.
- Haroche J, Amoura Z, Charlotte F, Gambotti L, Wechsler B, Cacoub P, Costedoat-Chalumeau N, Cluzel P, Grenier PA, Piette JC. Maladie d'Erdheim-Chester: étude monocentrique de 24 patients. La Revue de Médecine Interne. Volume 27- Supplément. December 2006, Pages S296-S297.
- O'Rourke R, Wong DC, Fleming S, Walker D. Erdheim–Chester disease: A rare cause of acute renal failure. Australasian Radiology (2007) 51, B48–B51.
- Dion E, Graef C, Haroche J, Renard-Penna R, Cluzel P, Wechsler B, Piette JC, Grenier PA. Imaging of Thoracoabdominal Involvement in Erdheim-Chester Disease. AJR 2004; 183:1253-1260.