



P.FAJADET

Enfant de 10 ans

Asymptomatique







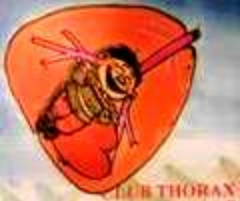

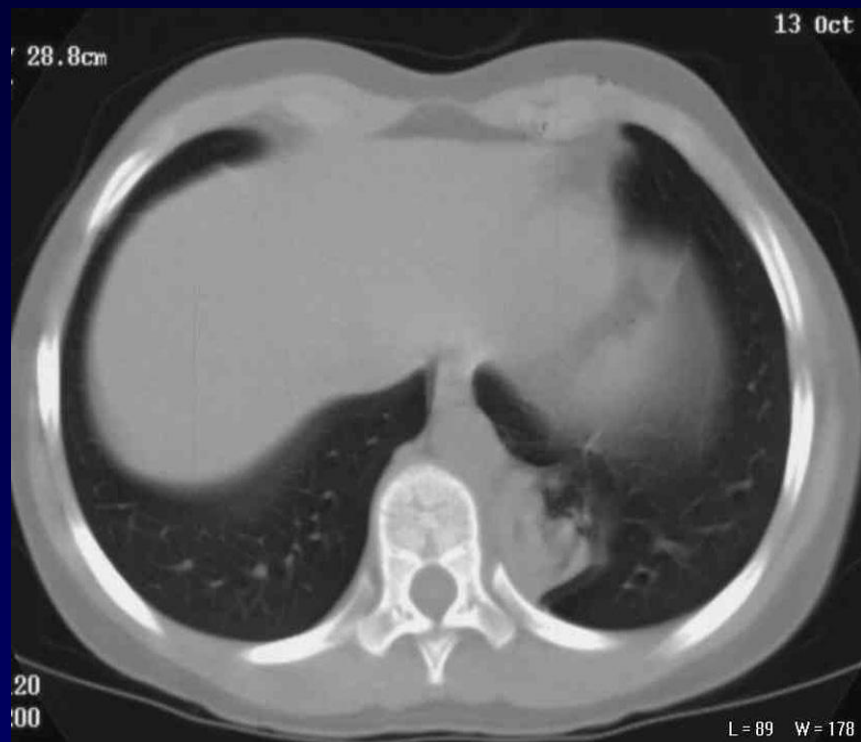

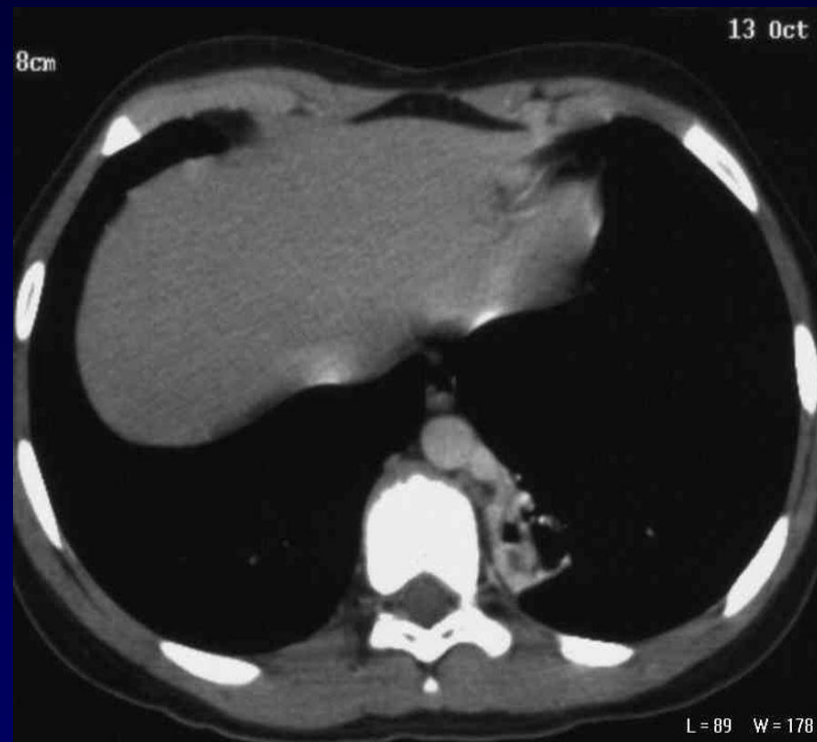

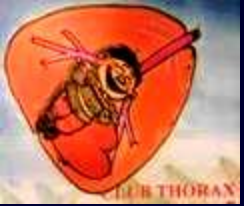

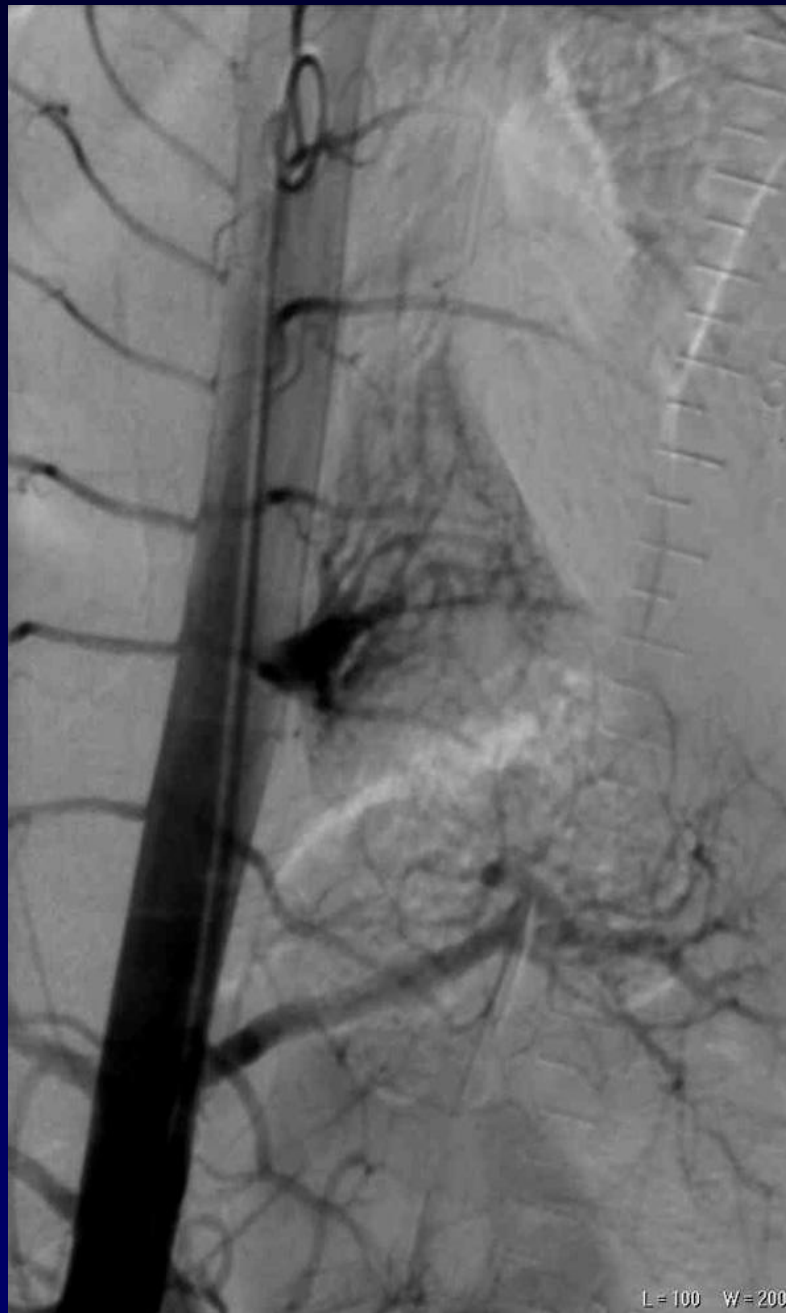

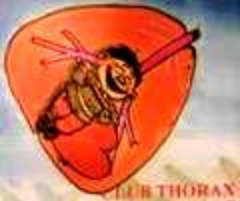

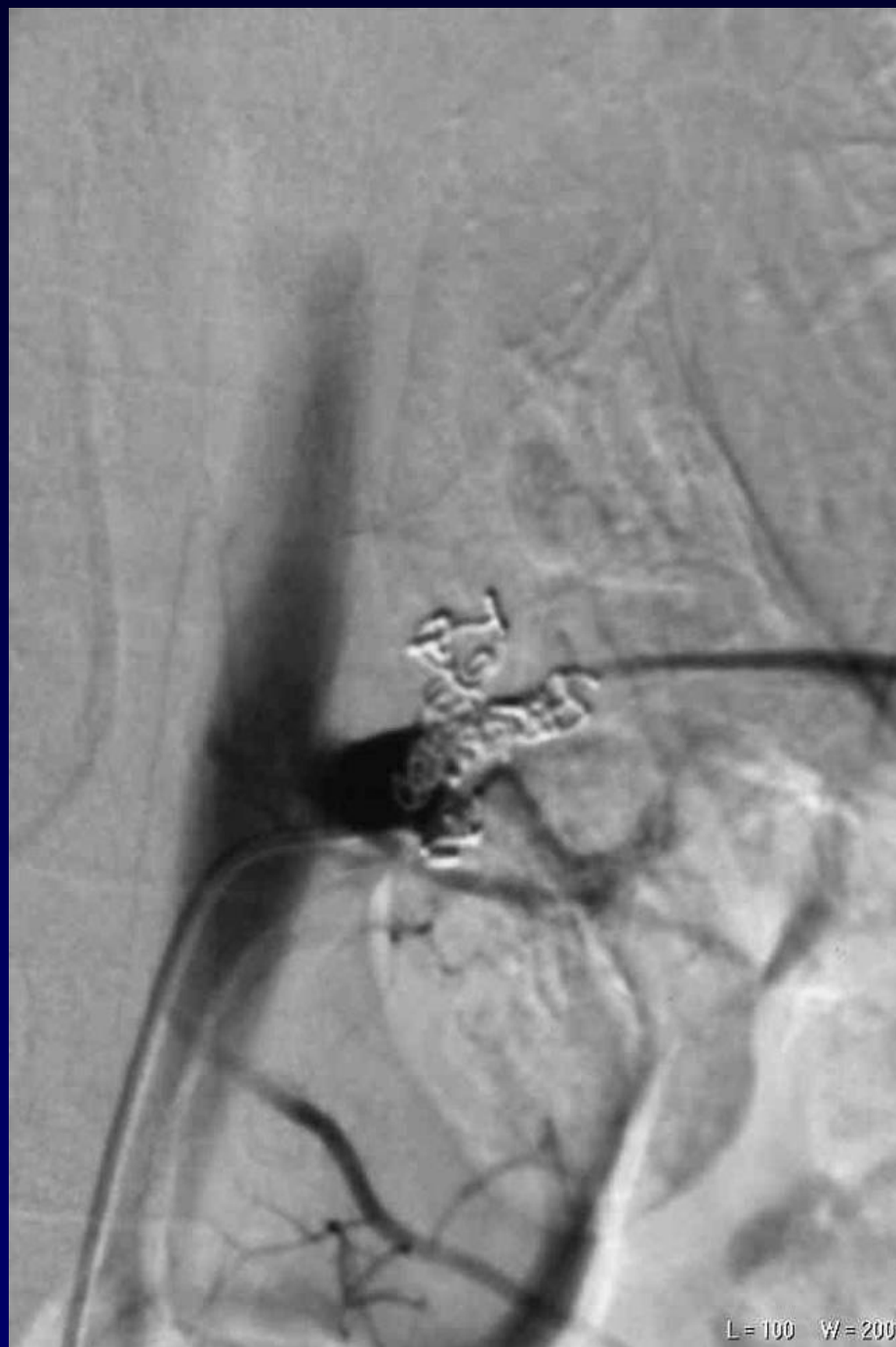

L = 100 W = 200





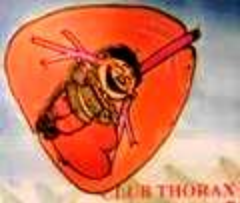

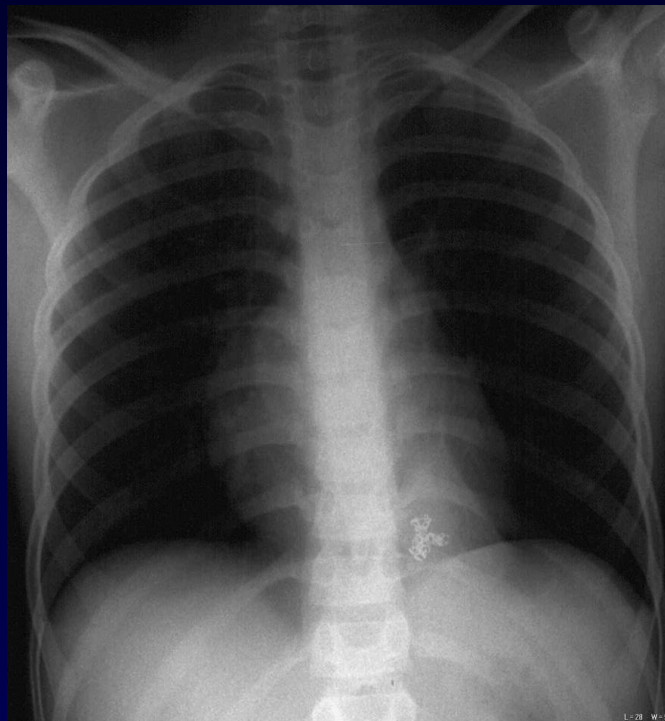

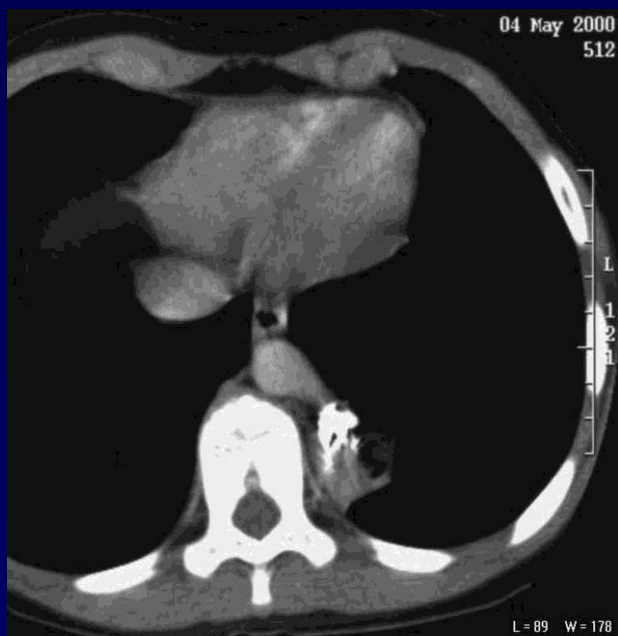

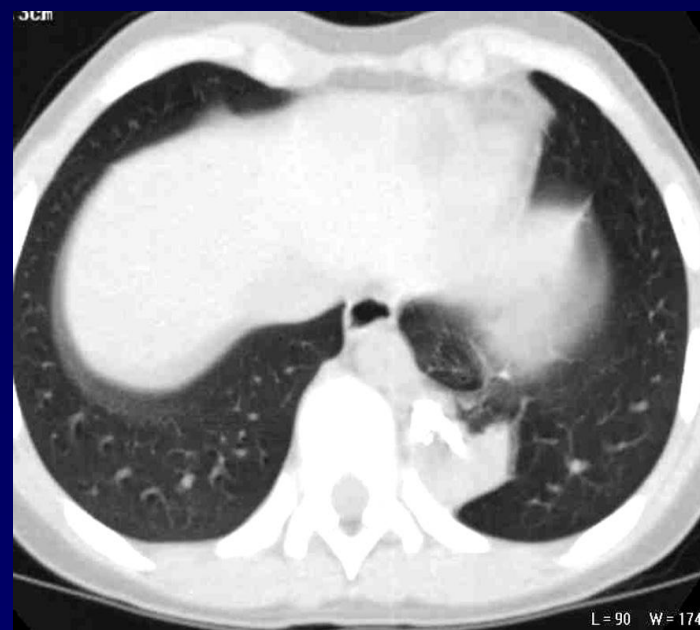

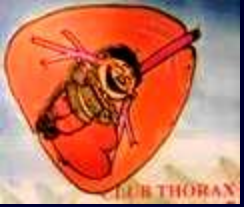

Diagnostic ?



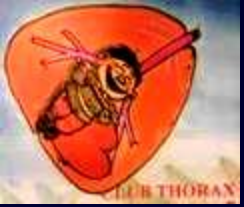

SEQUESTRATION PULMONAIRE

TRAITEMENT PAR VASO-OCCLUSION

**(aspect morphologique post-thérapeutique de la
séquestration voisin de l'aspect au départ)**